

Individual Canine Retraction Using T Loop

A case of 29 yrs old adult female patient with Angles class II division I subdivision, malocclusion on skeletal class II bases, came to the department with the chief complaint of forwardly placed upper front teeth, treatment planned was, extraction of all four first premolars, relieve crowding in the lower arch and, reduce proclination in the upper arch and to attain class 1 molar relation.



Pretreatment frontal photograph



Pre treatment smiling photograph



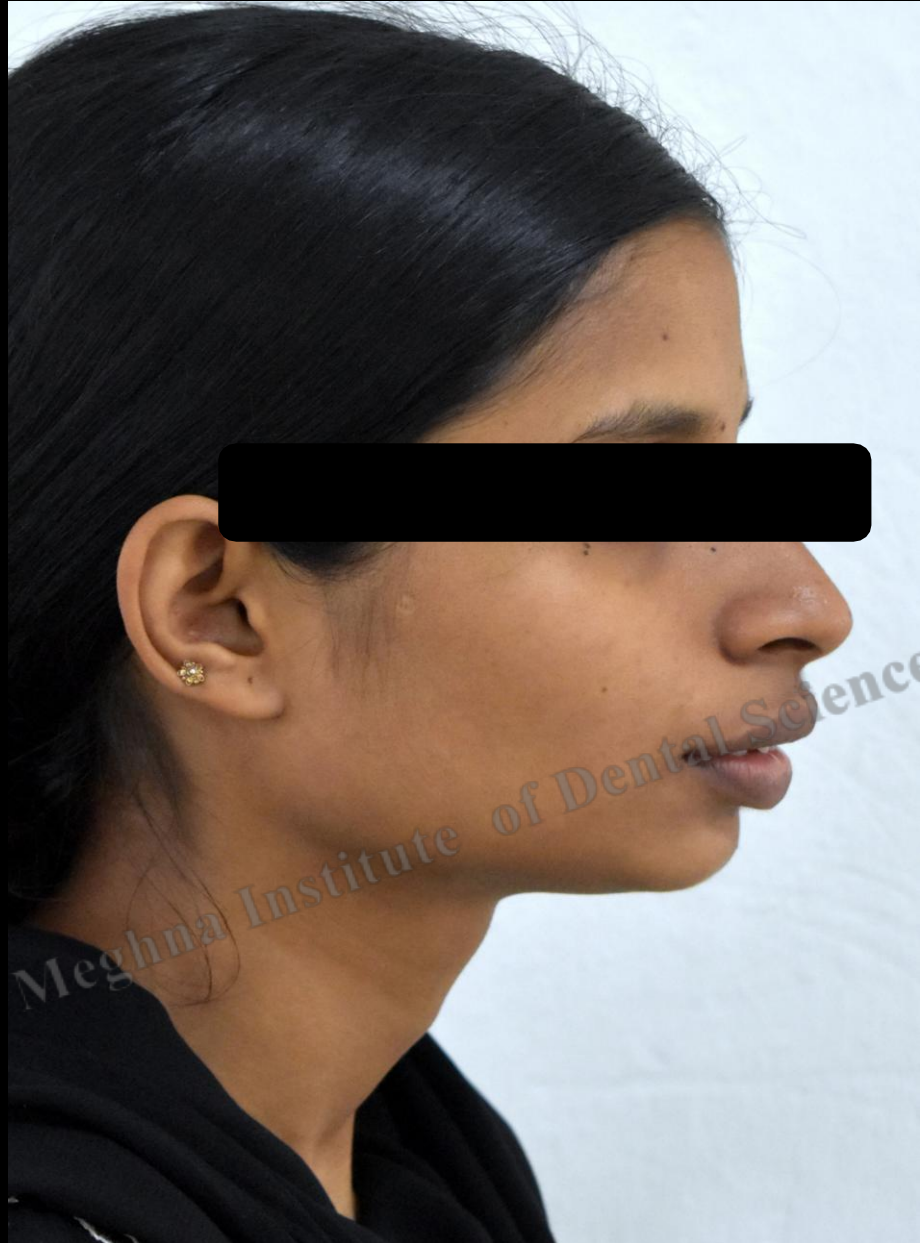

Pre treatment lateral photograph



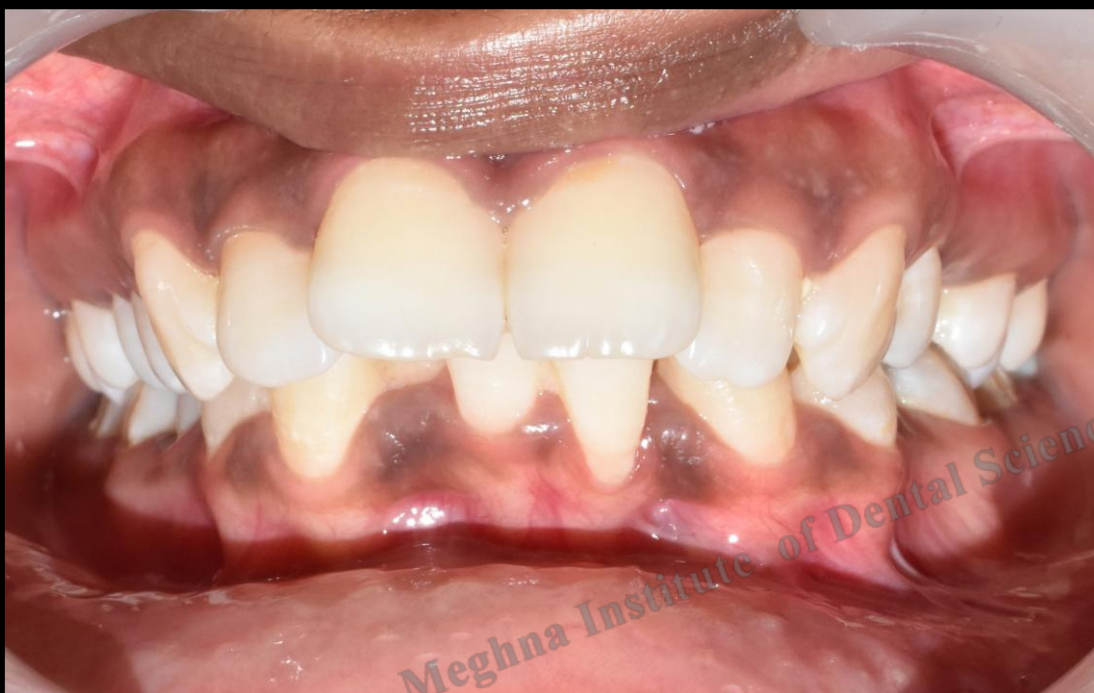

Pre treatment intraoral frontal view



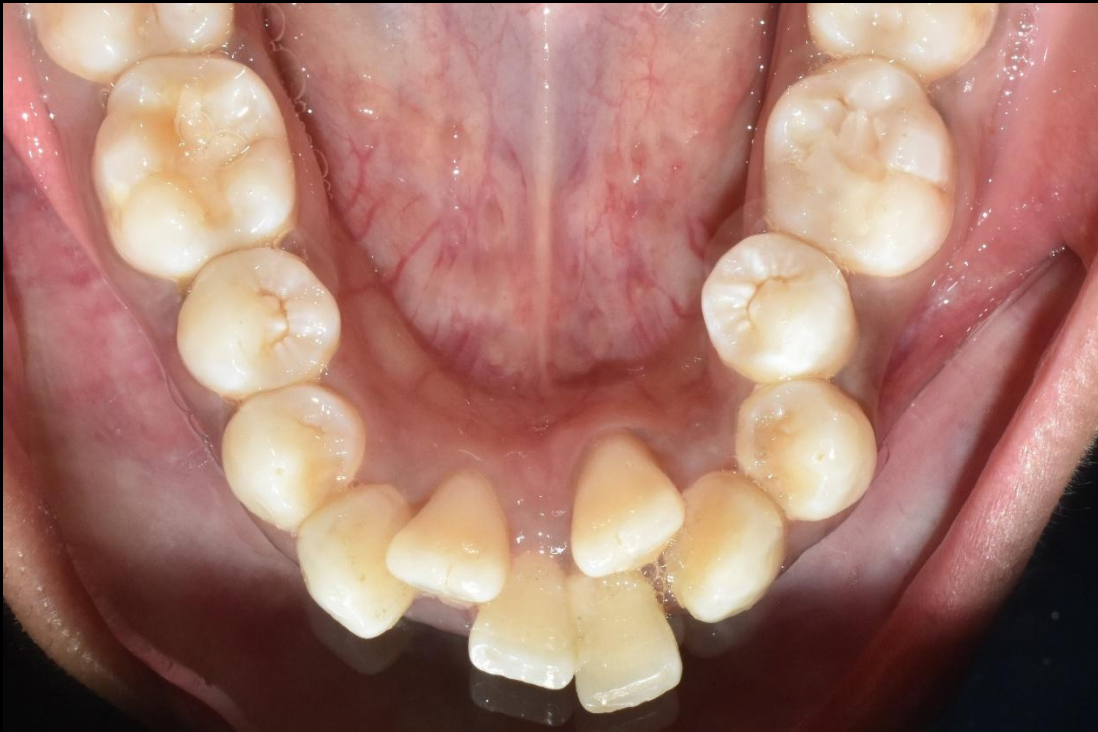

Pretreatment intraoral mandibular occlusal view



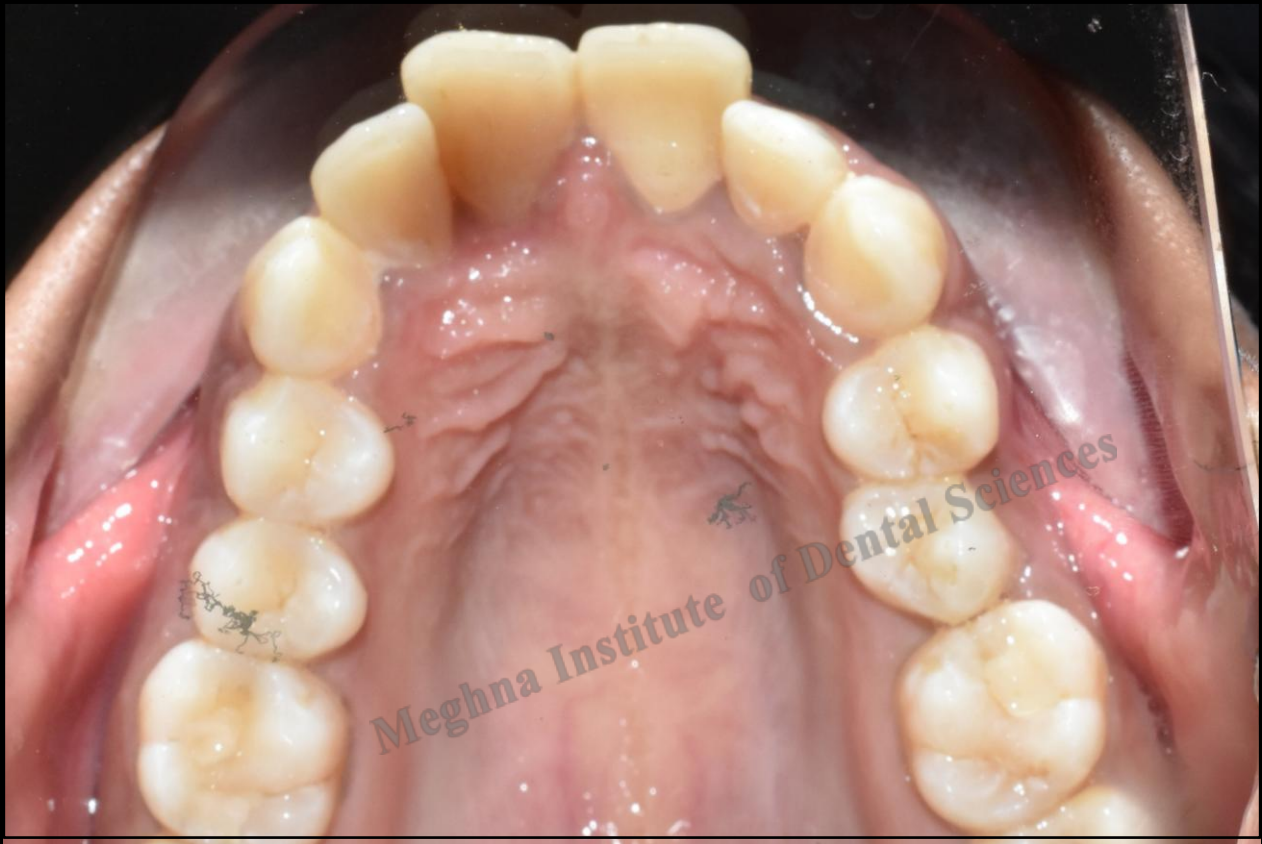

Pretreatment intraoral maxillary occlusal view



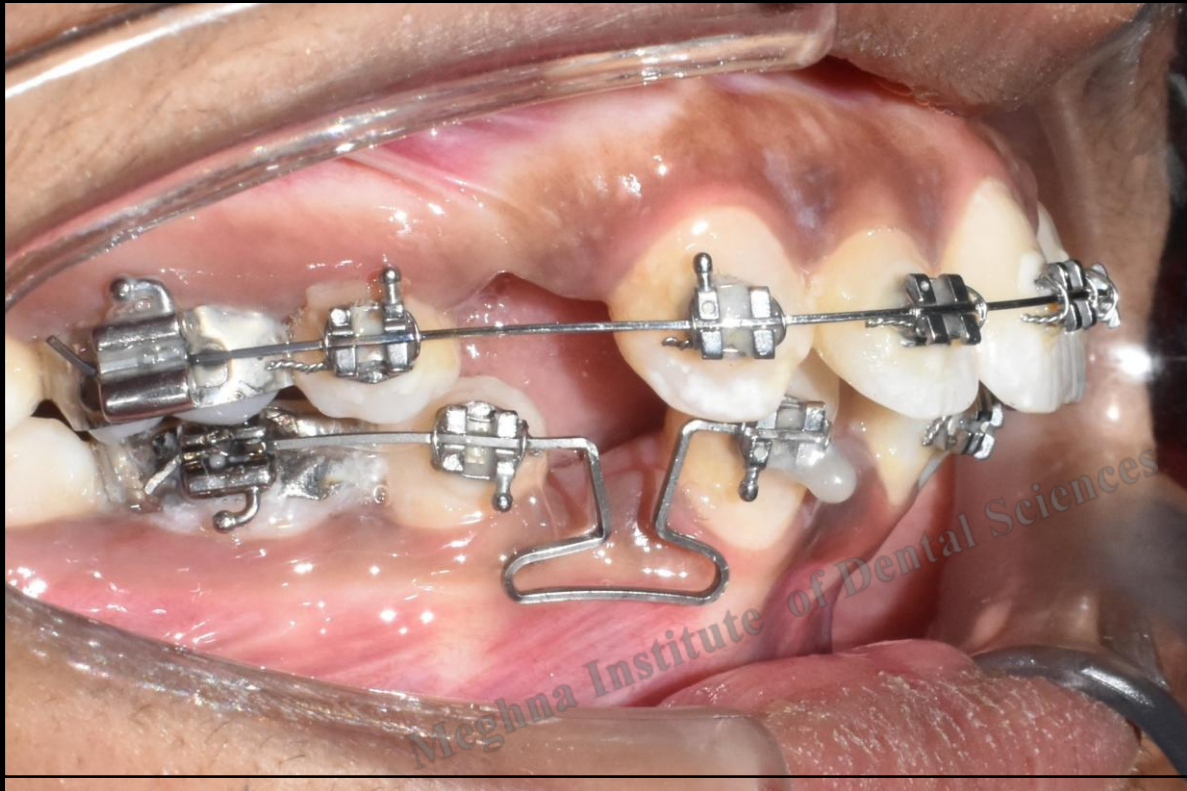

T loop placed in fourth quadrant for individual canine retraction



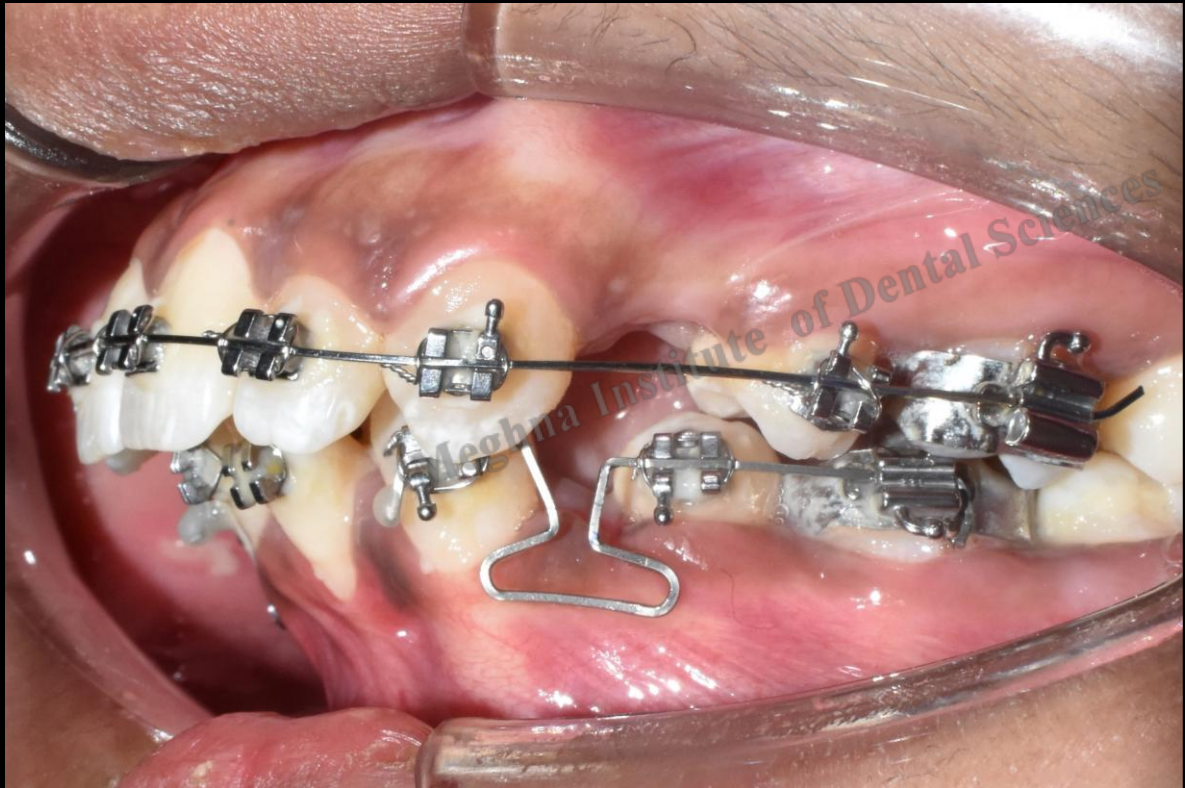

T loop placed in third quadrant for individual Canine retraction



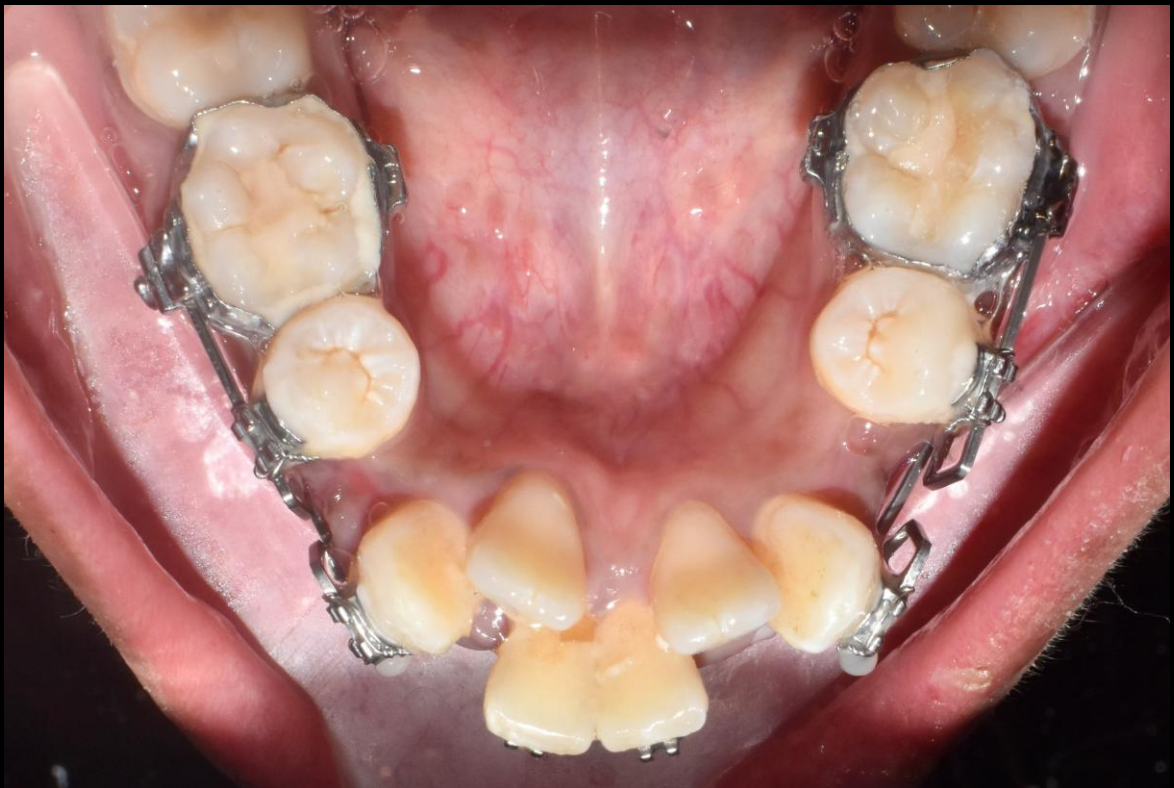

Intraoral Mandibular occlusal view with T loops



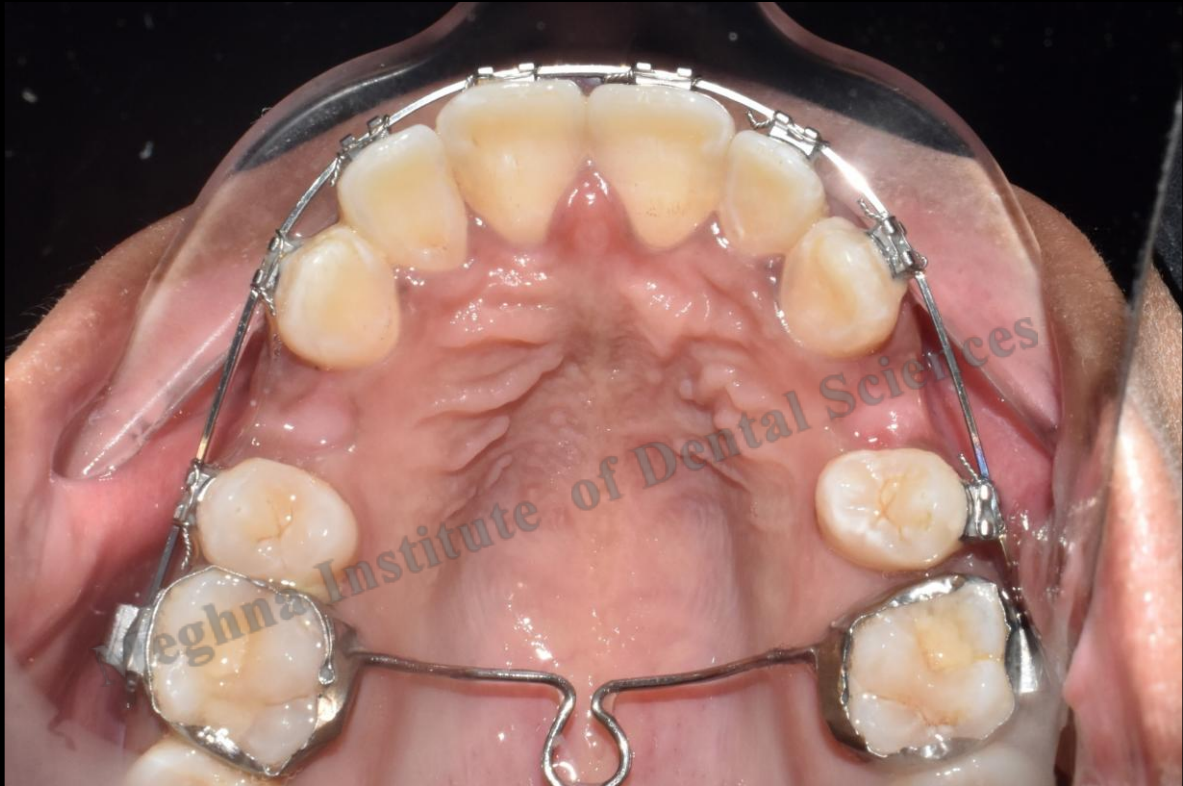

Intraoral Maxillary occlusal view



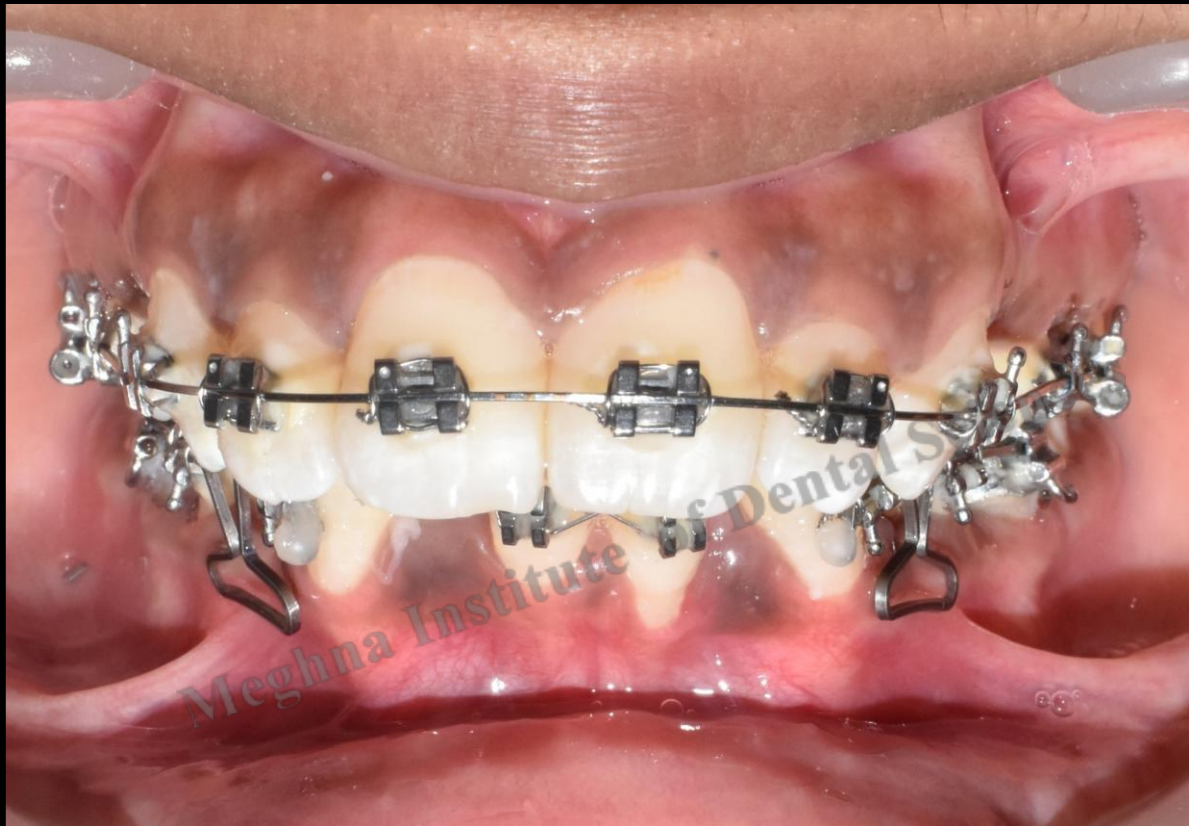

Intraoral Frontal picture with T loops



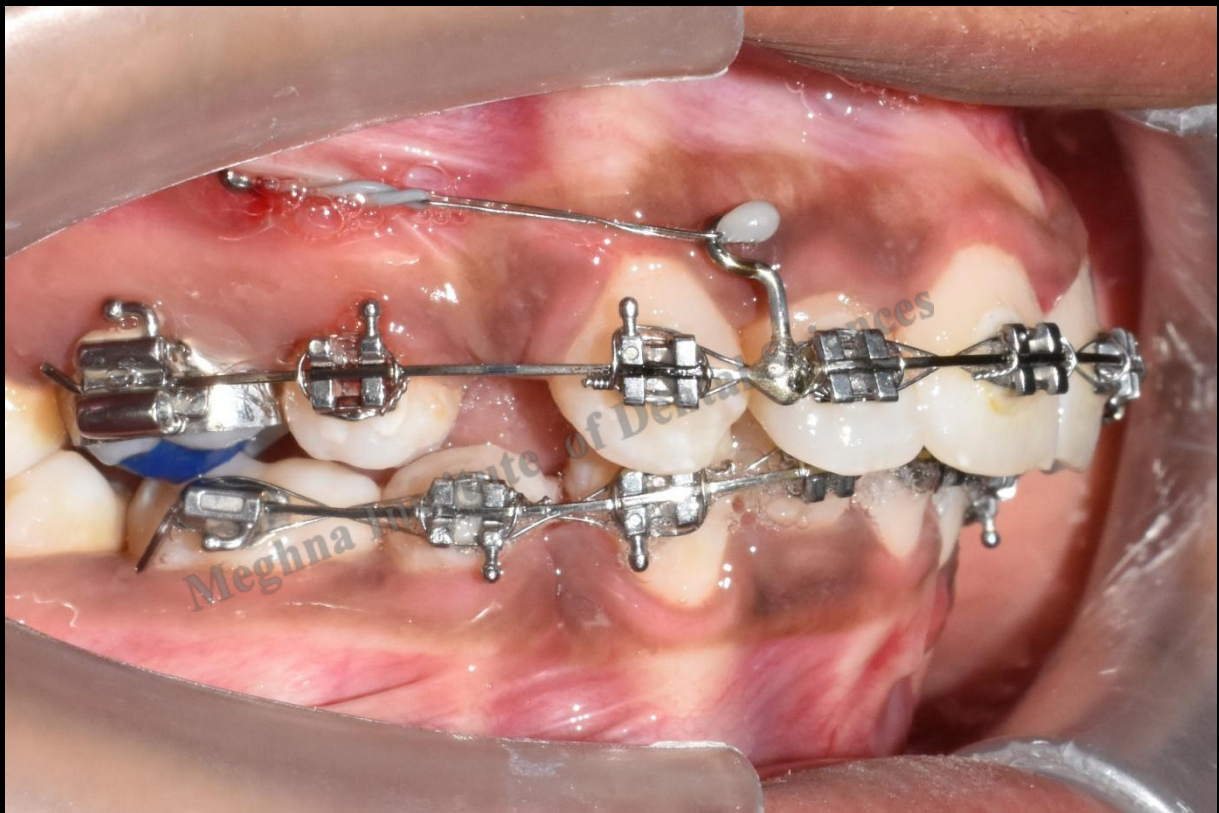

Present stage intraoral right lateral



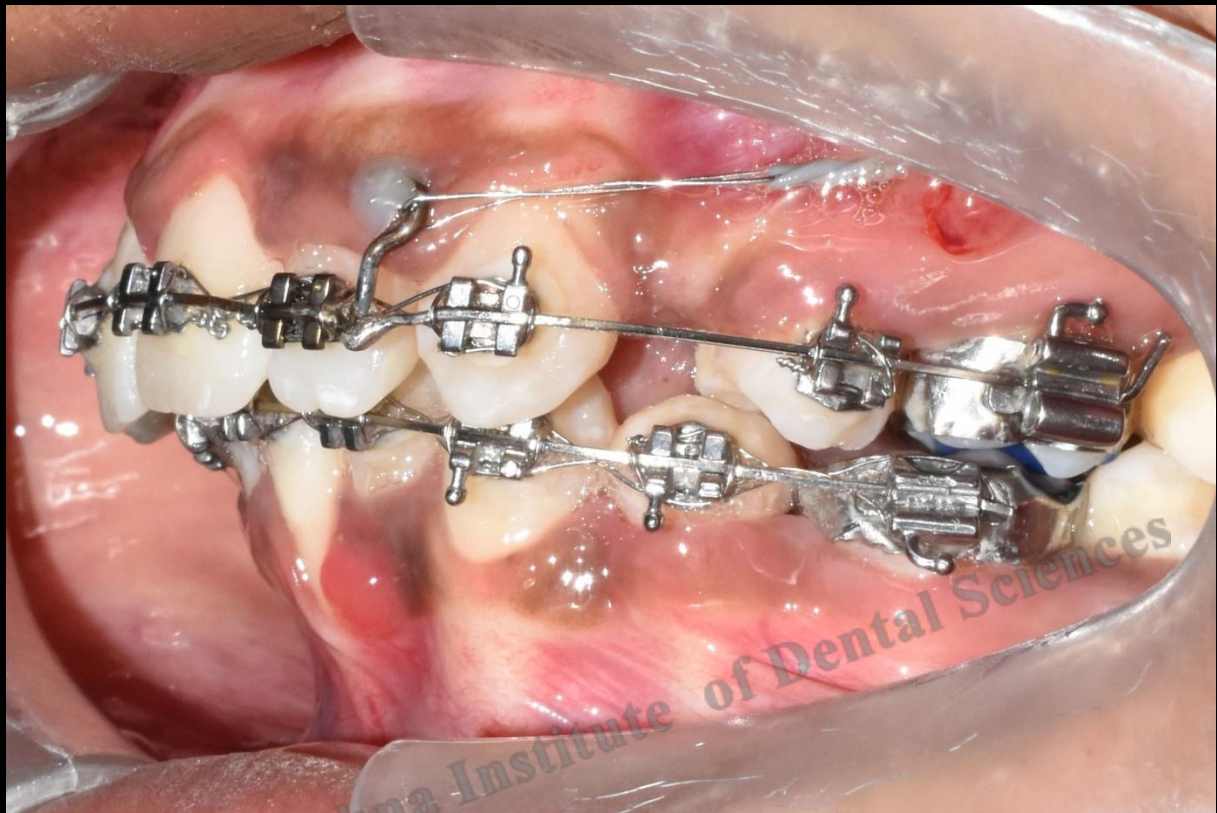

Present stage - intraoral left lateral view



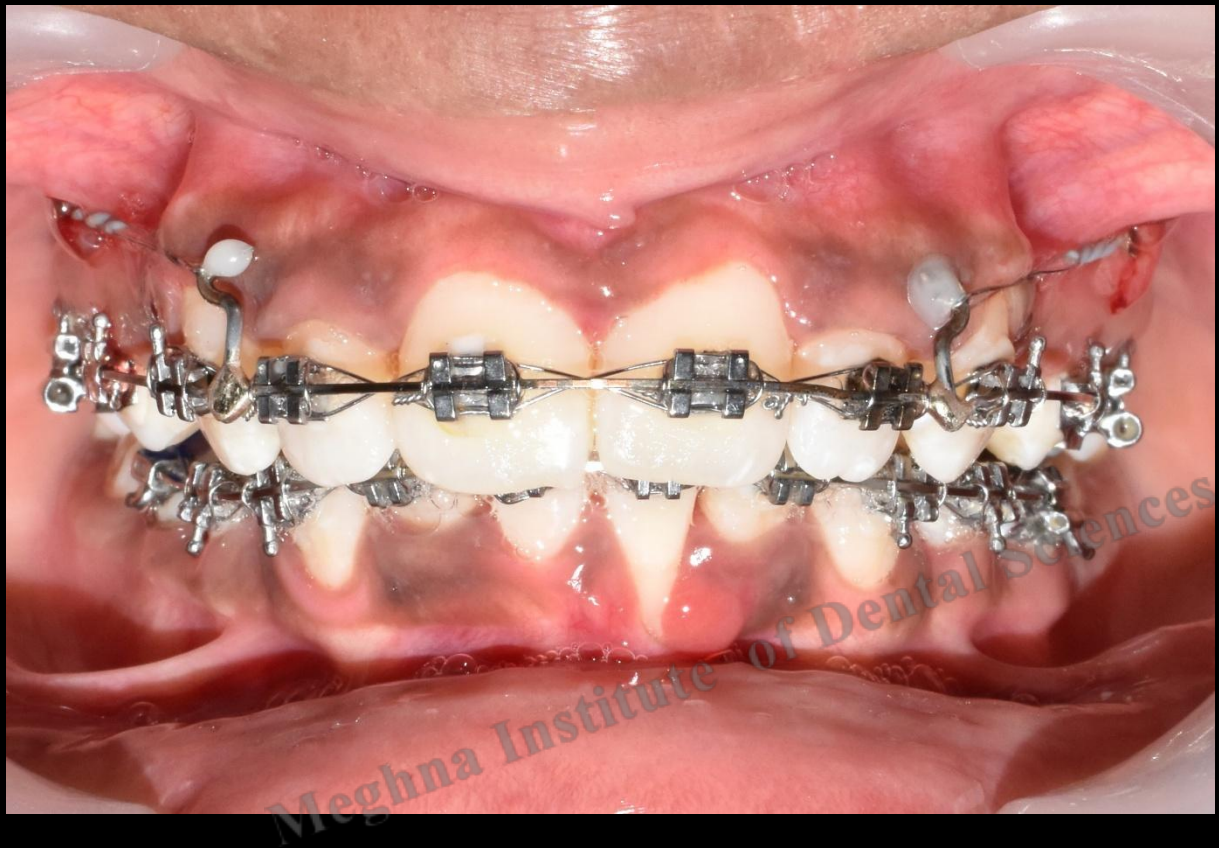

Present stage - intraoral frontal view



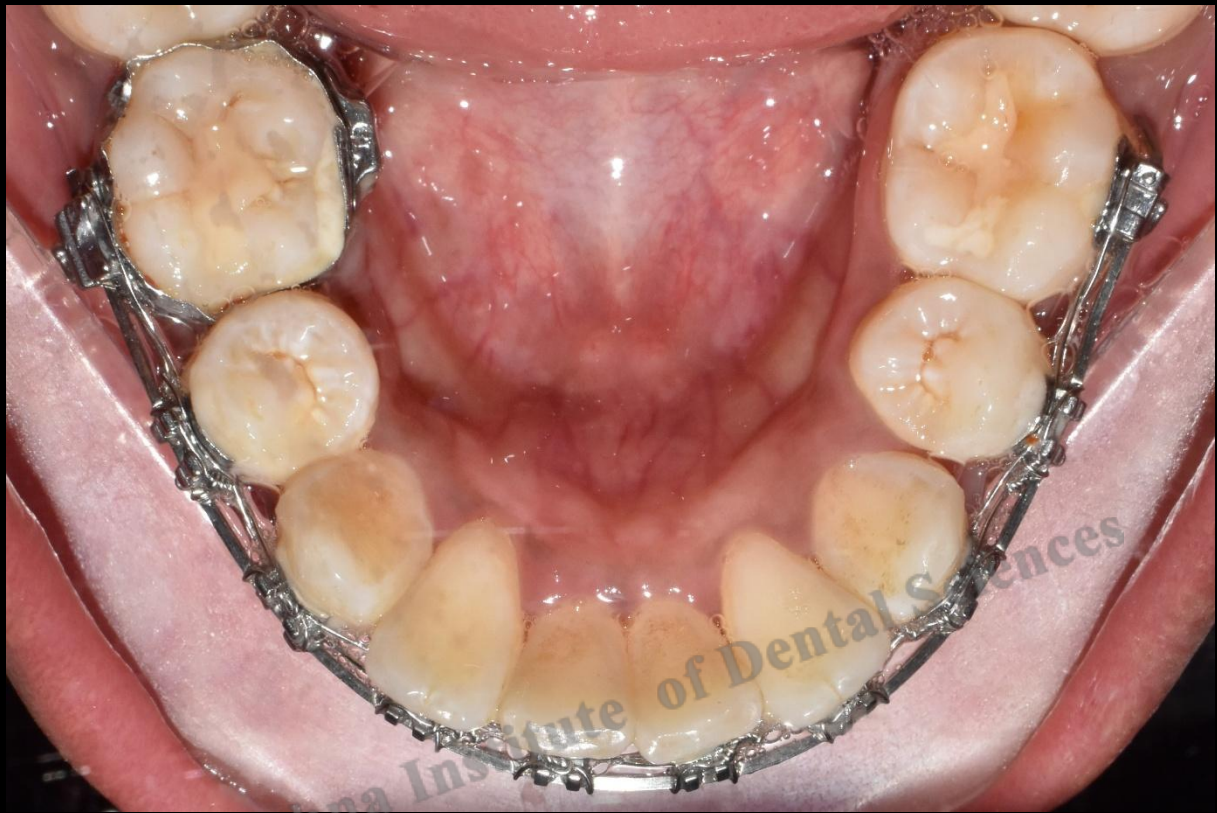

Present stage - intraoral mandibular occlusal view



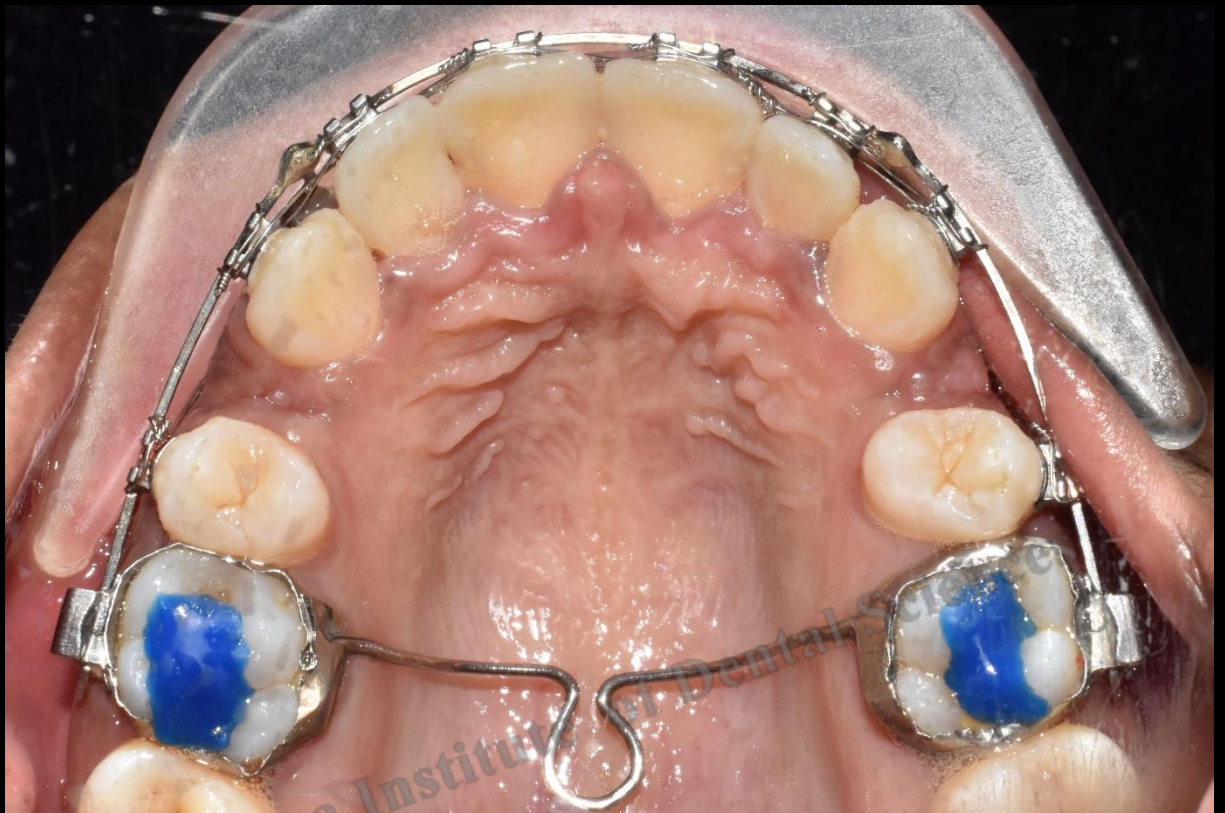

Present stage - intraoral maxillary occlusal view



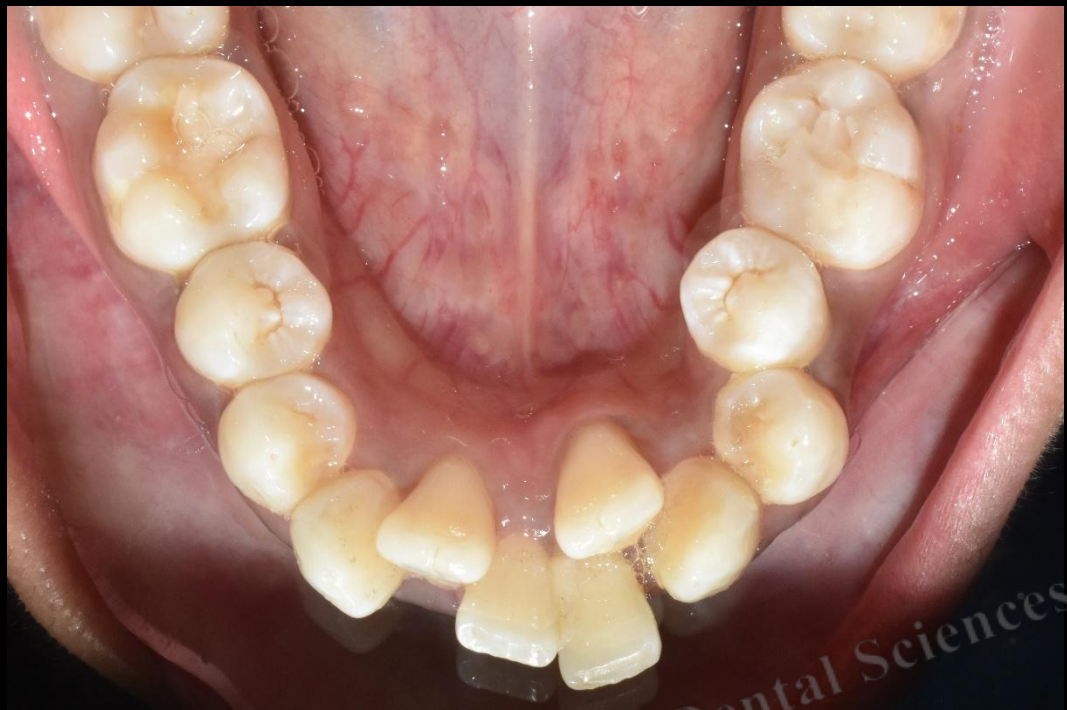

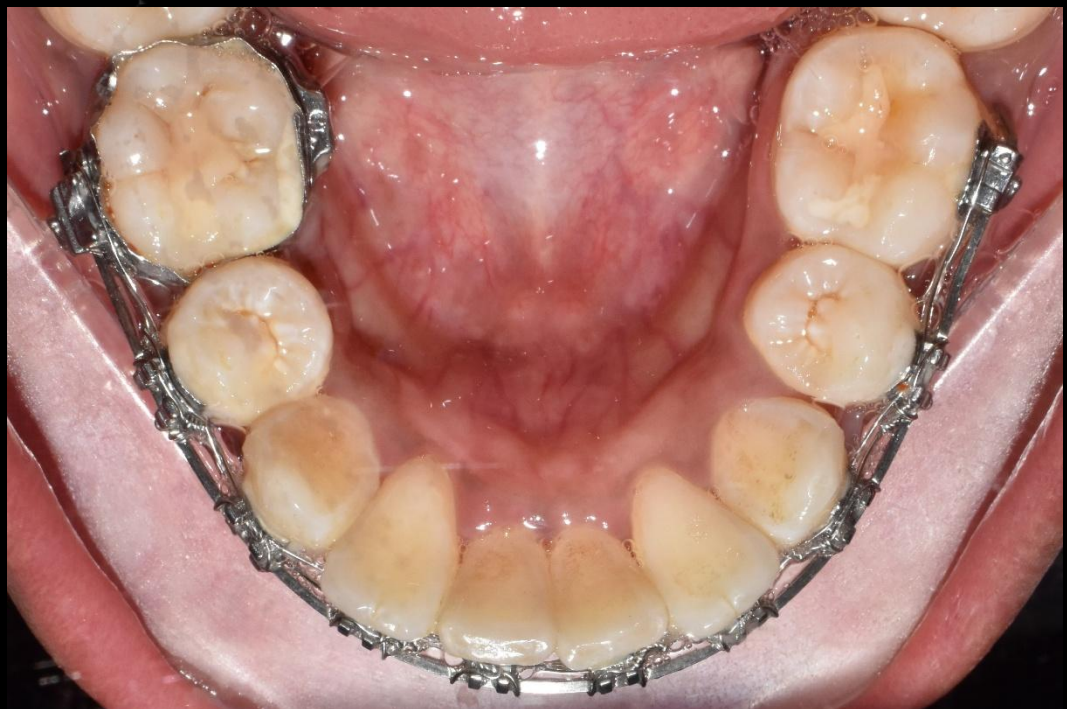

Intraoral Mandibular occlusal view comparison



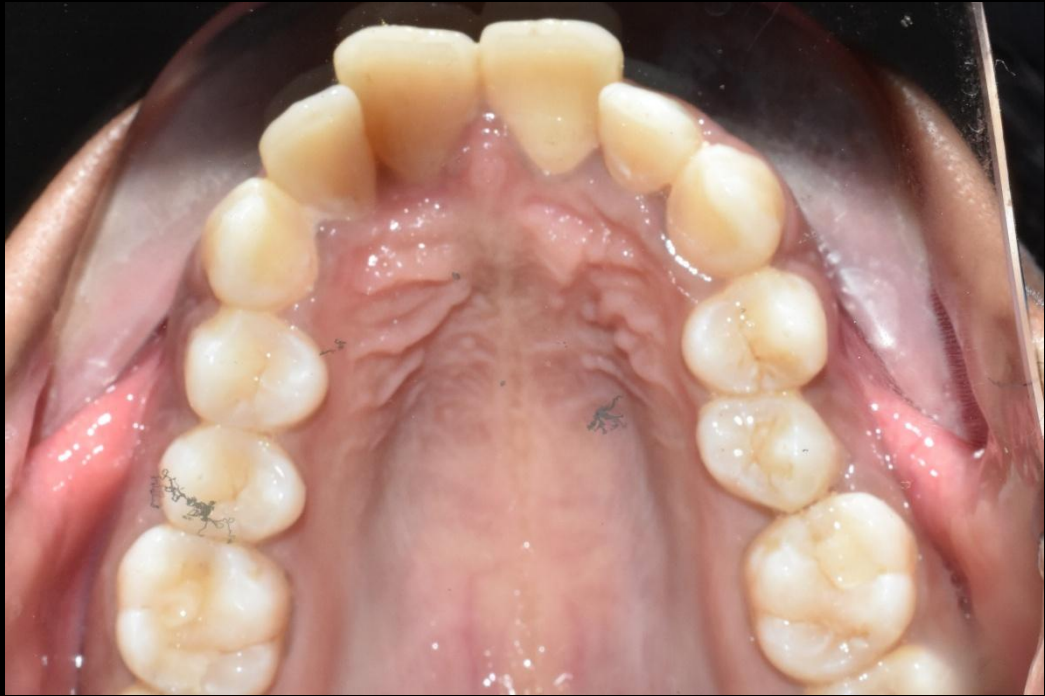

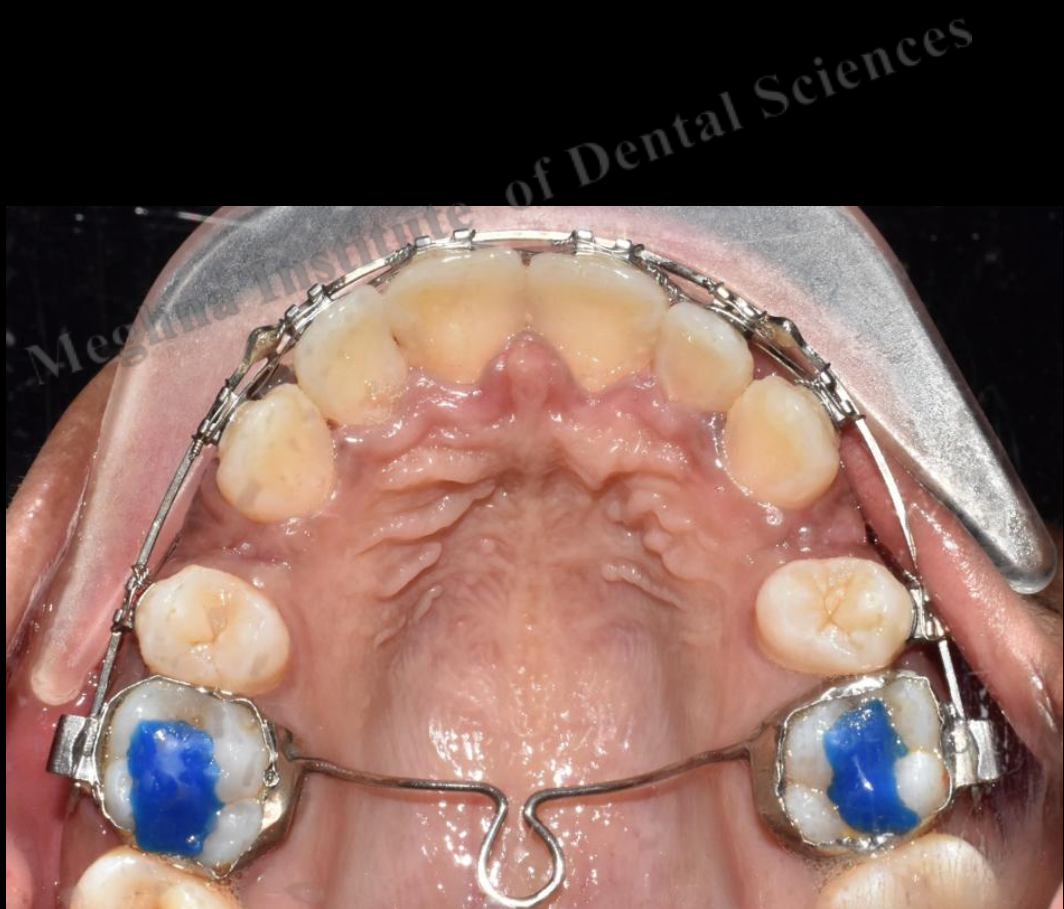

Intraoral Maxillary occlusal view comparison



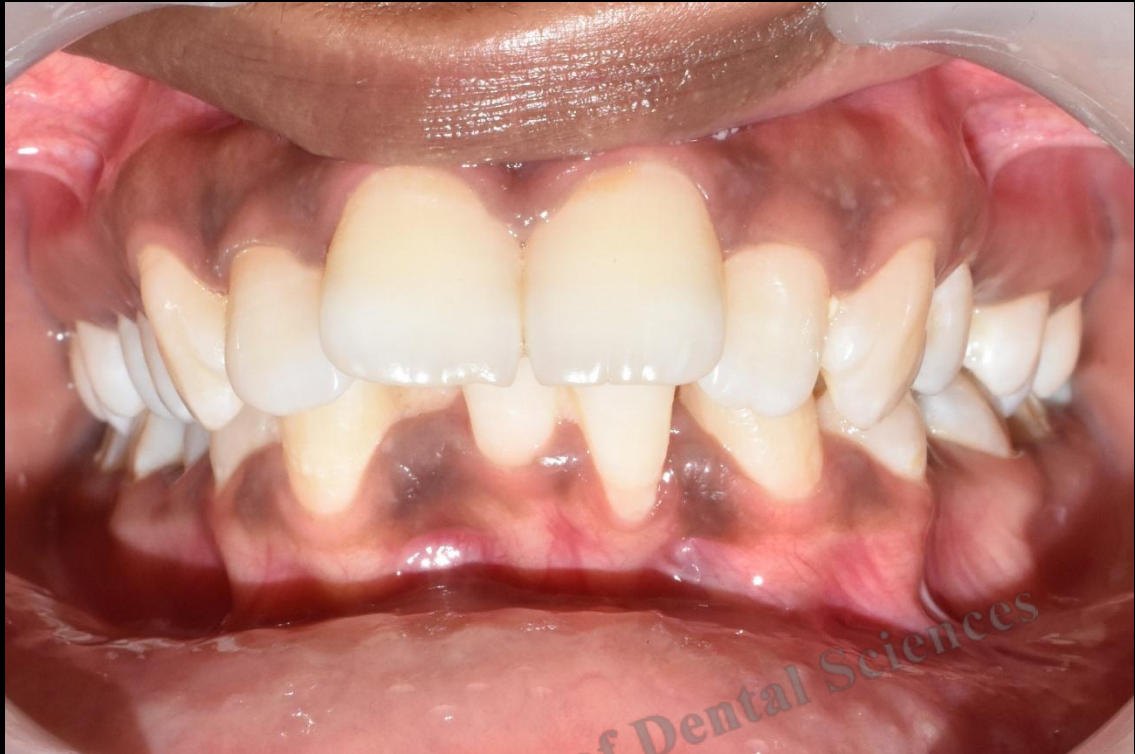

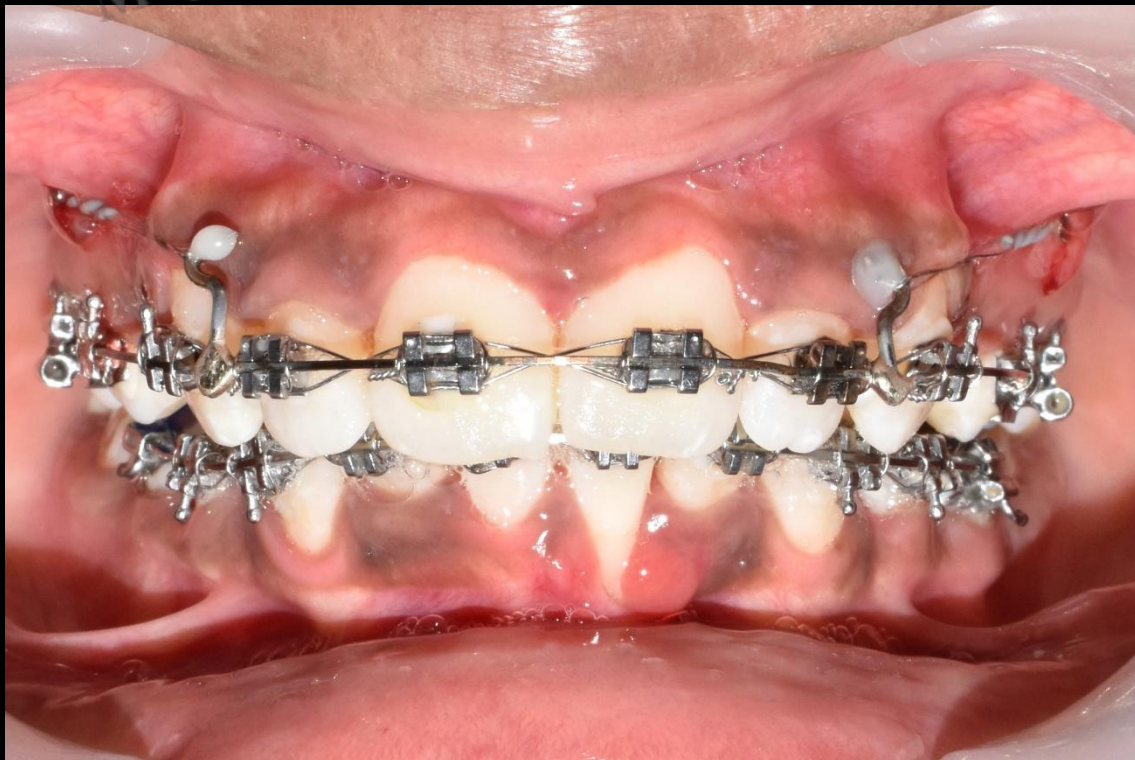

Intraoral Frontal view comparision



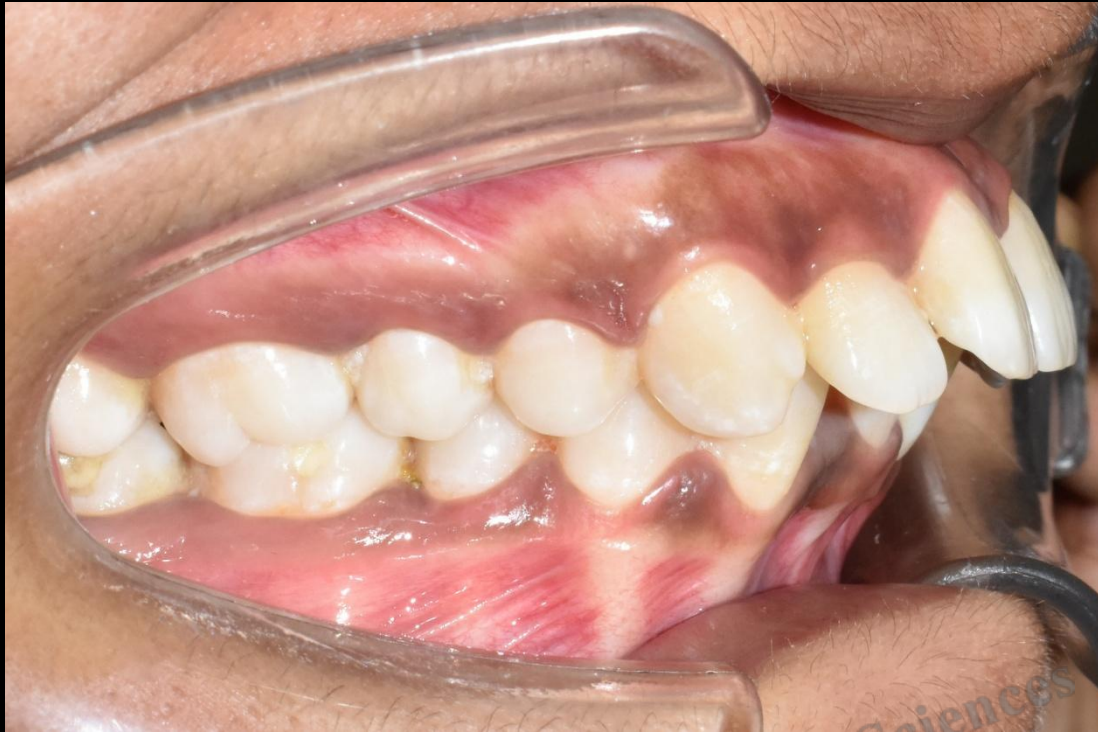

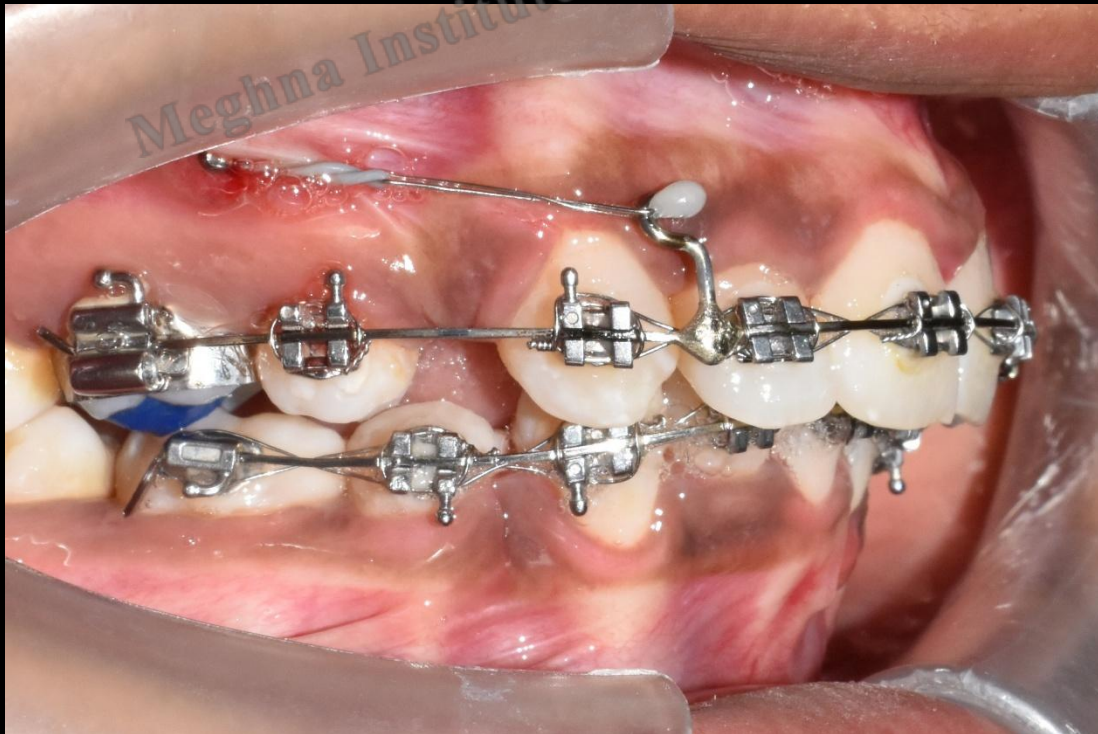

Intraoral right lateral view comparison



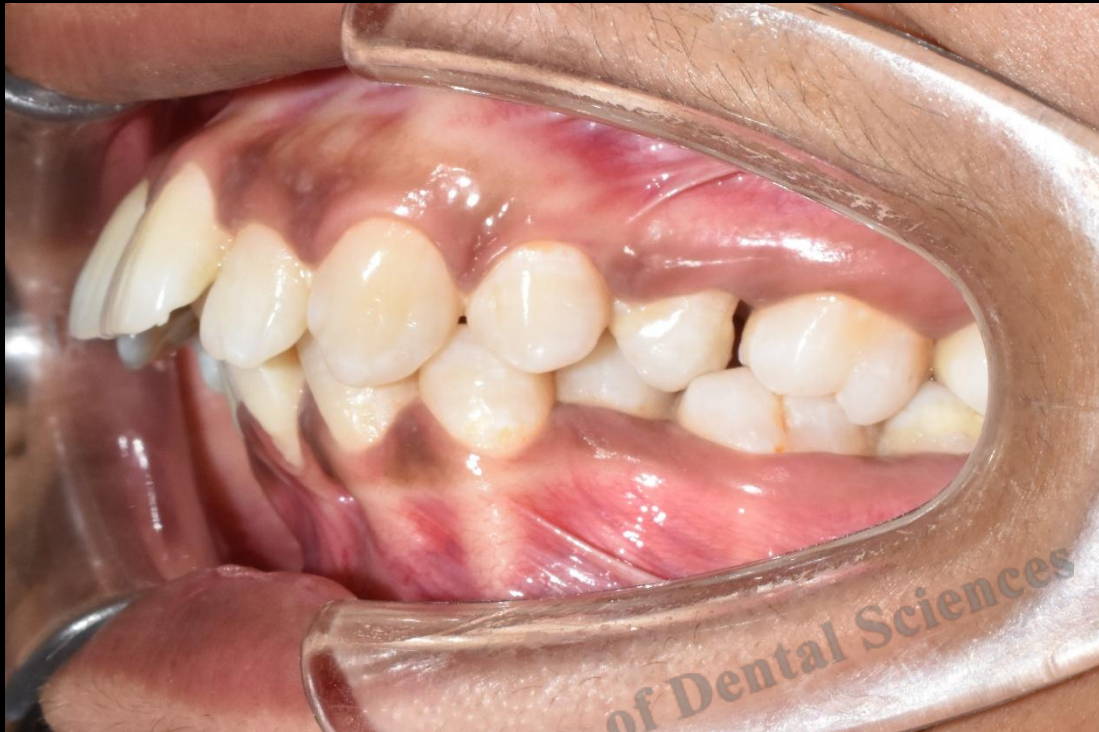

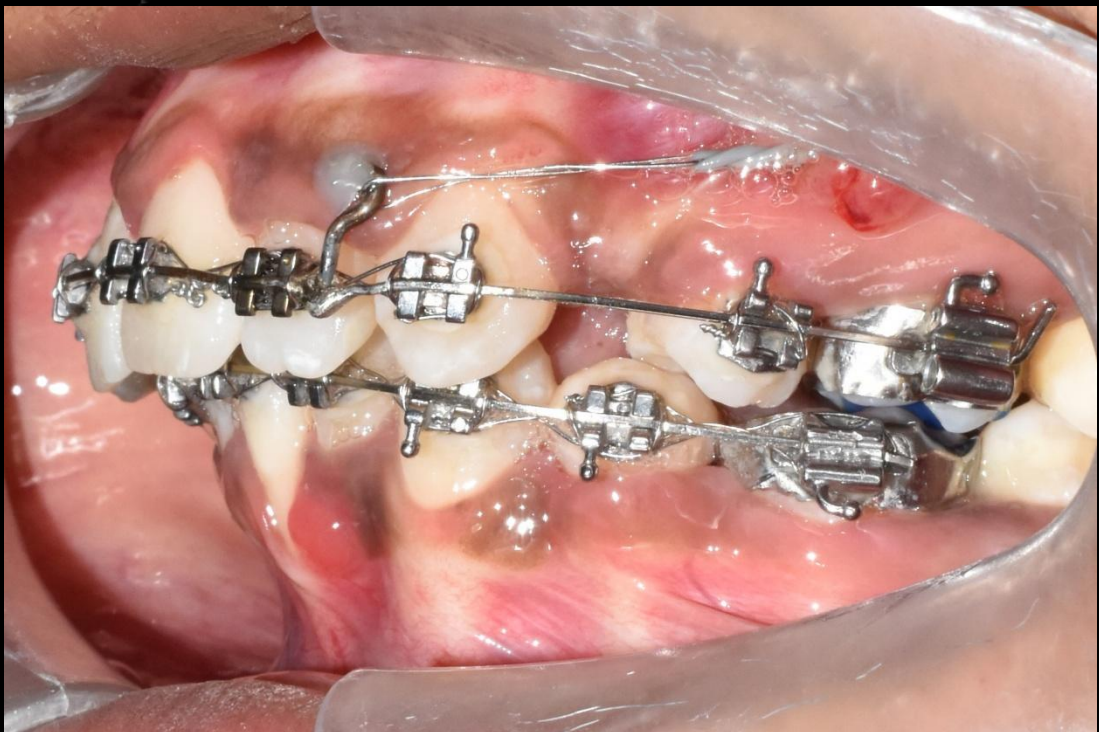

Intraoral left lateral view comparison