A Case of Inflammatory Gingival Hyperplasia

A 49-year-old male patient reported to the department of Oral and Maxillofacial Surgery, with painless gingival growth in relation to 11 12 13 14 15 which gradually reached to current clinical presentation.

Surgical excision was done, and tissues approximated with interrupted suturing.



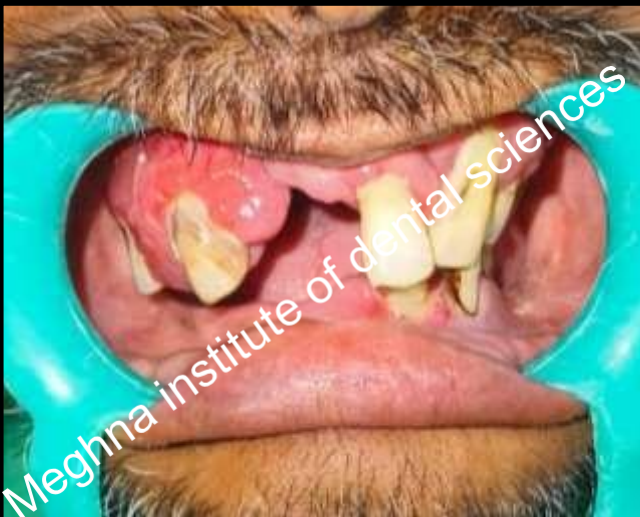

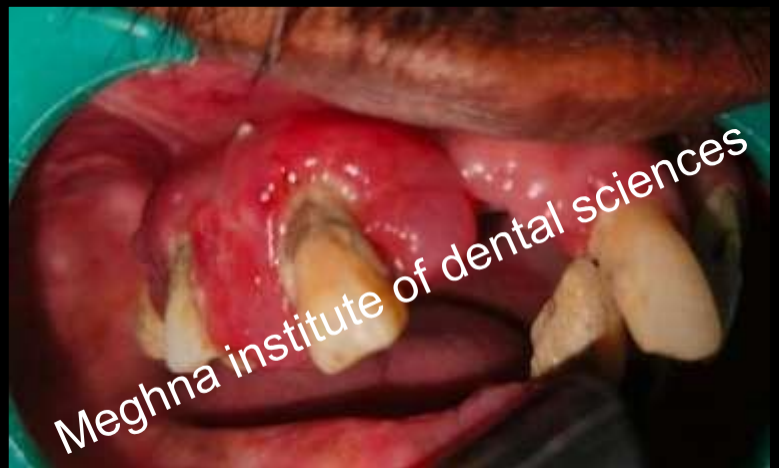

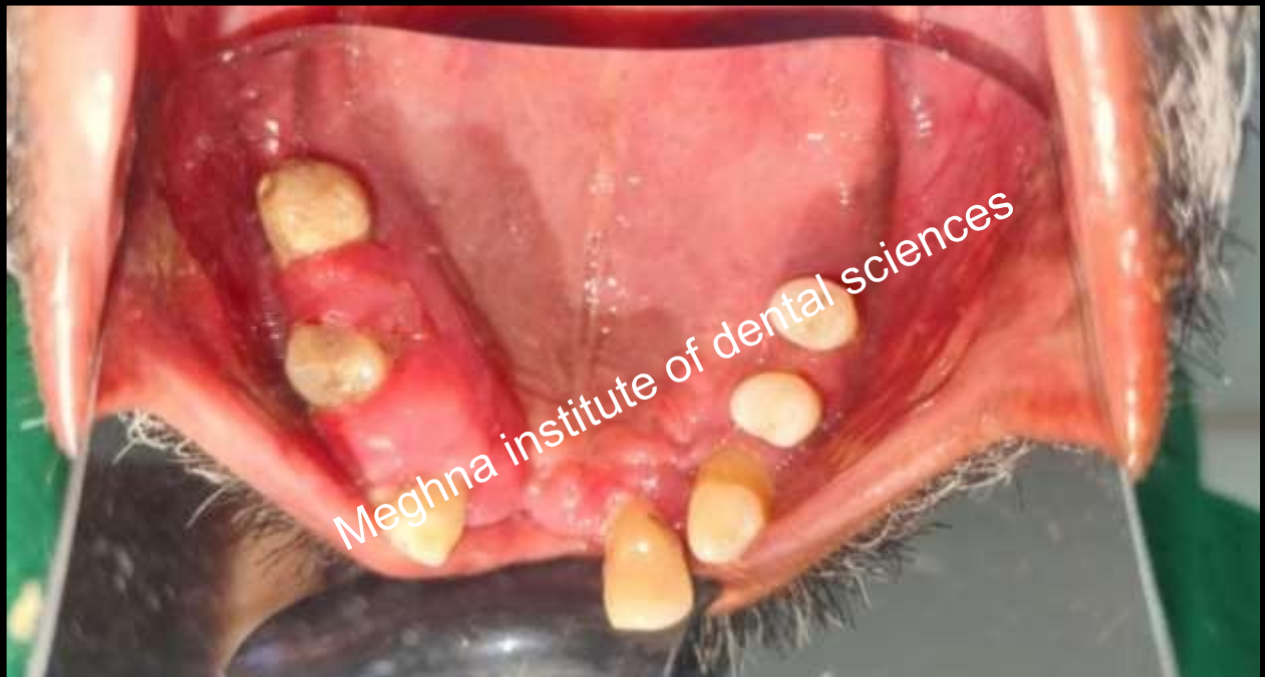

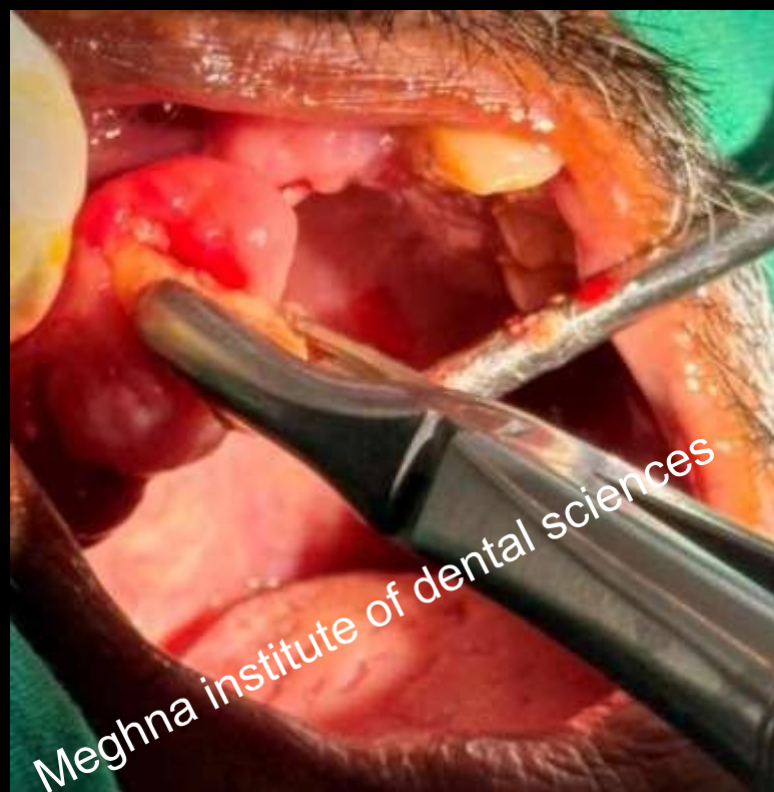

Extraction of offending teeth

Excision of tissue in toto



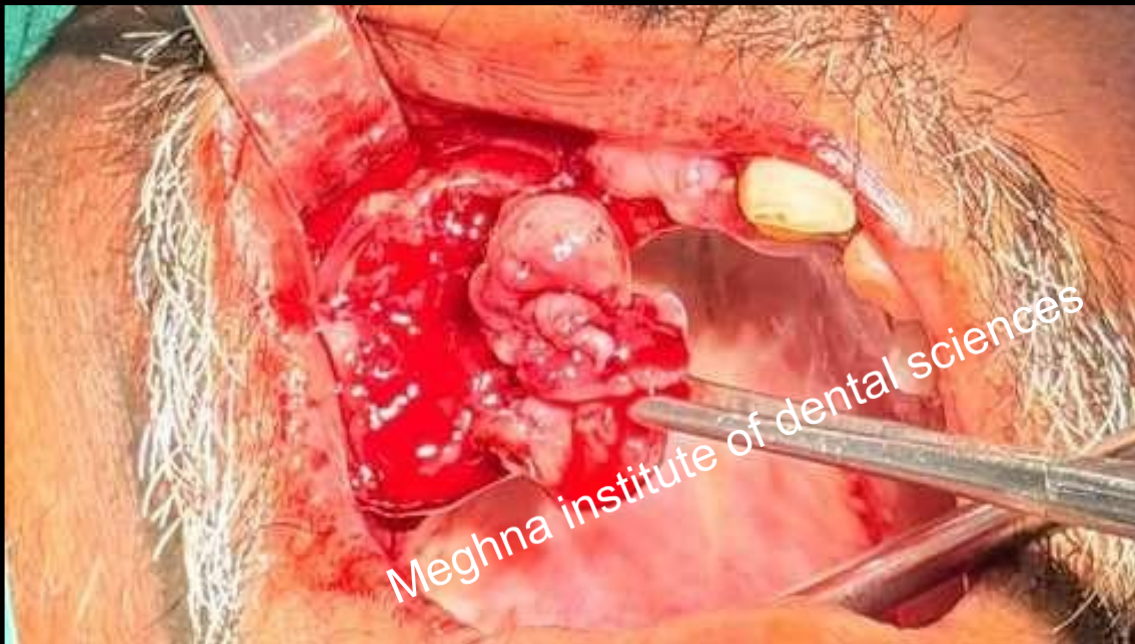

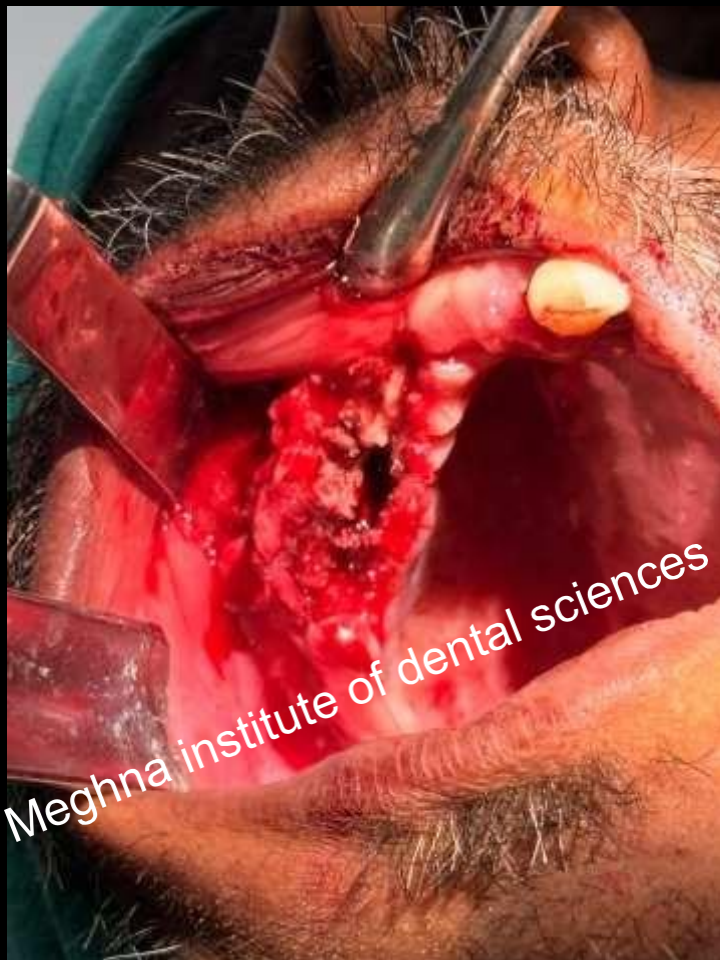

Wide local excision of lesion



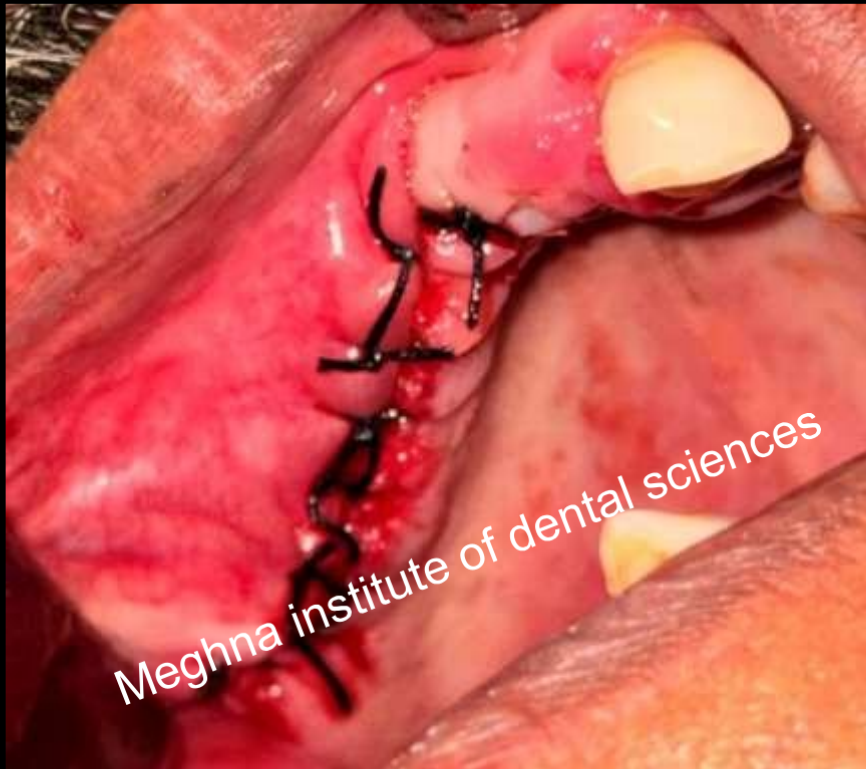

Closure



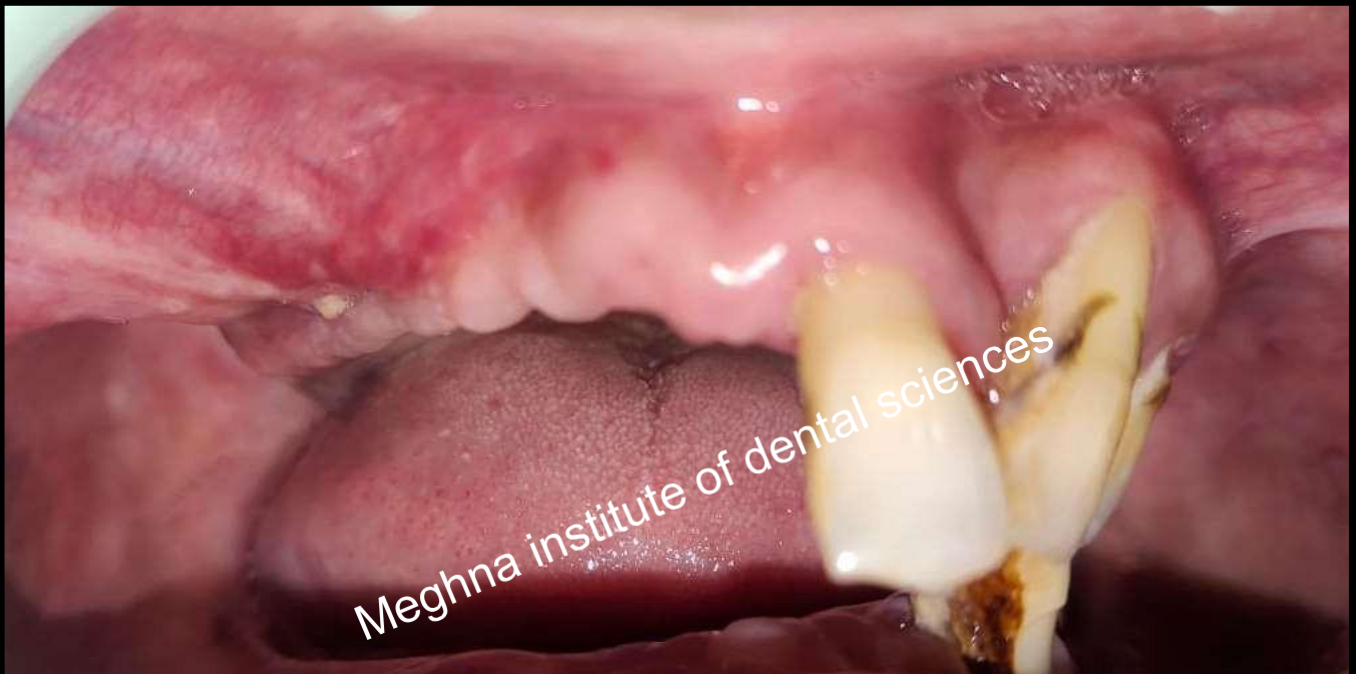

Follow up