

FINGER PROSTHESIS

A 26 year old female patient reported to the DEPARTMENT OF ORAL AND MAXILLOFACIAL PROSTHODONTICS AND IMPLANTOLOGY, with partially amputated left little finger following a traumatic injury.

A custom-made silicone finger prosthesis was fabricated to restore esthetics and improve the patient's confidence.



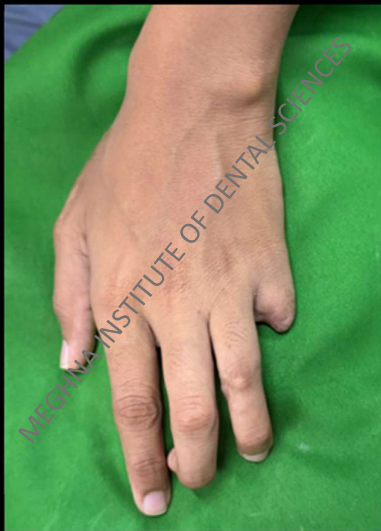

DORSAL SIDE



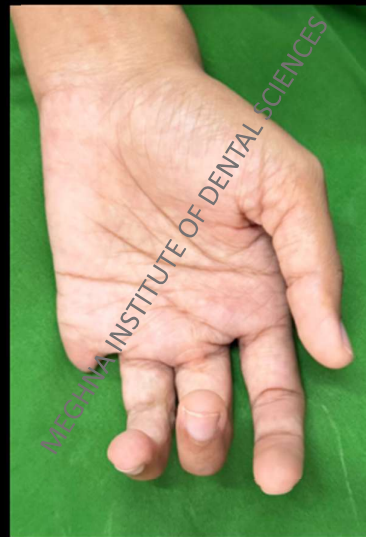

PALMER SIDE



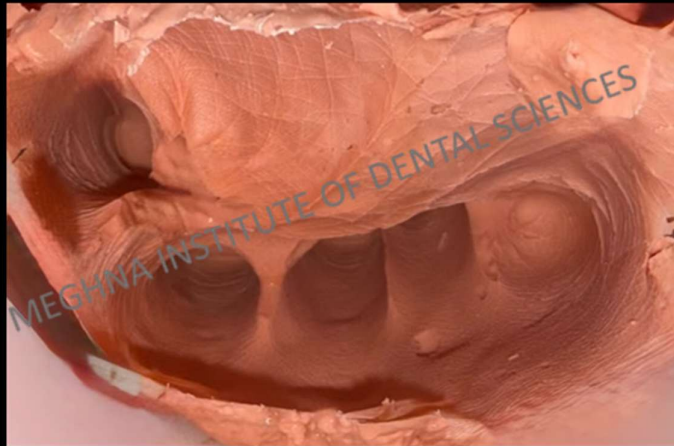

DIAGNOSTIC IMPRESSION



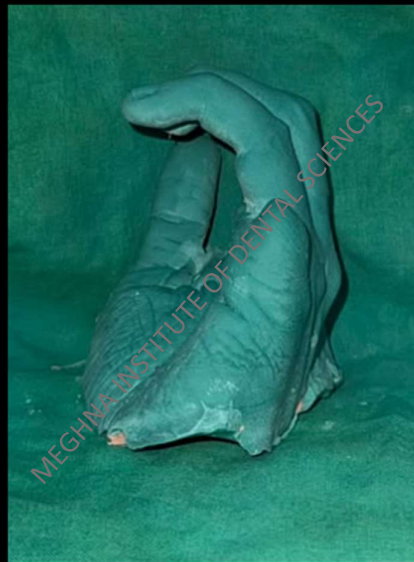

DIAGNOSTIC CAST



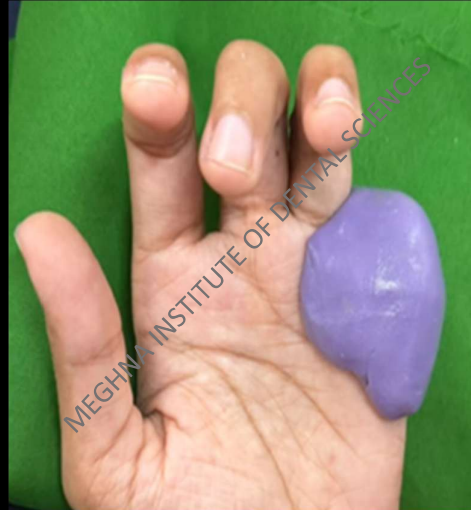

IMPRESSION WITH PUTTY



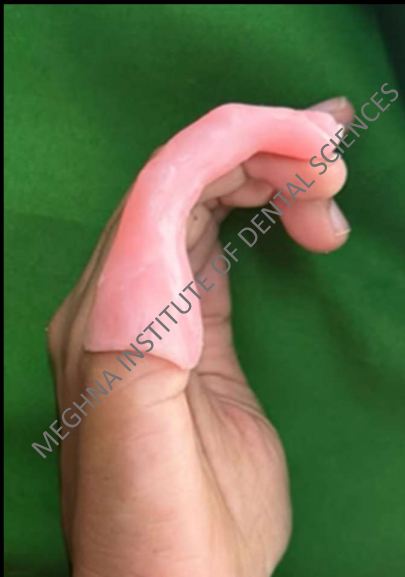

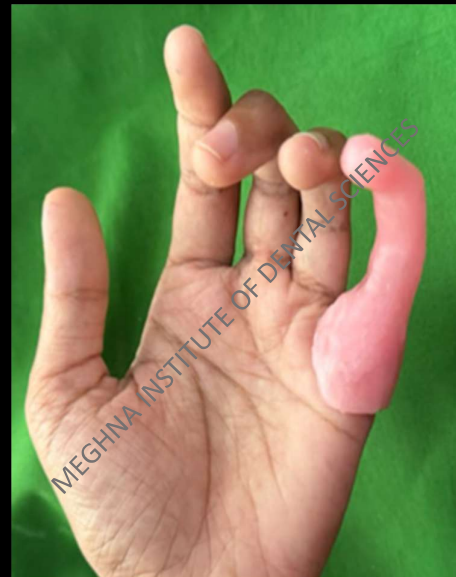

WAX PATTERN TRY IN



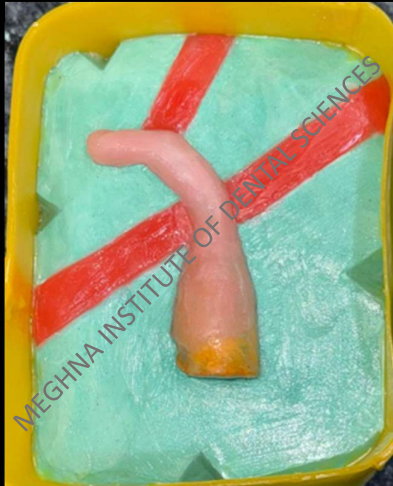

DEWAXING



PACKING



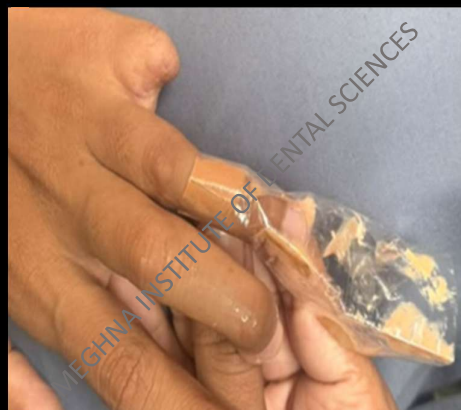

SHADE MIXING AND MATCHING



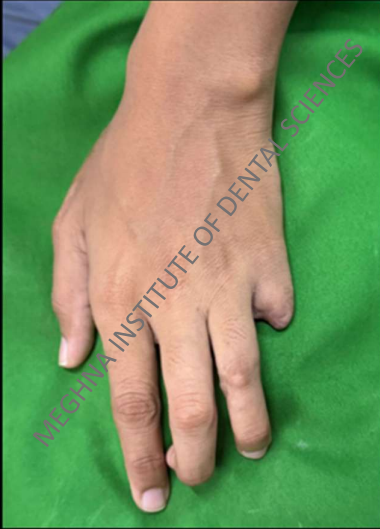

PRE OP



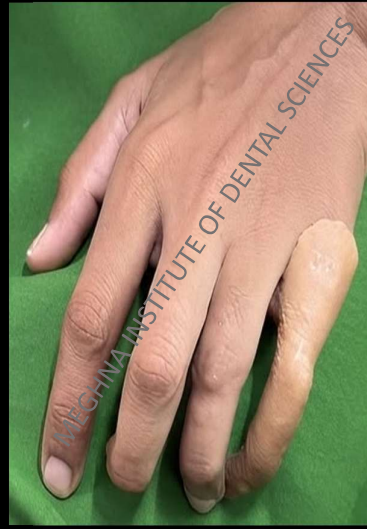

POST OP