

Skeletal Class II Correction Using Twin Block Appliance

A 13-year-old adolescent female patient by name ANJALI has reported with chief complaint of forwardly placed upper front teeth region . treatment was planned to correct retrognathic mandible to attain class 1 molar relation.



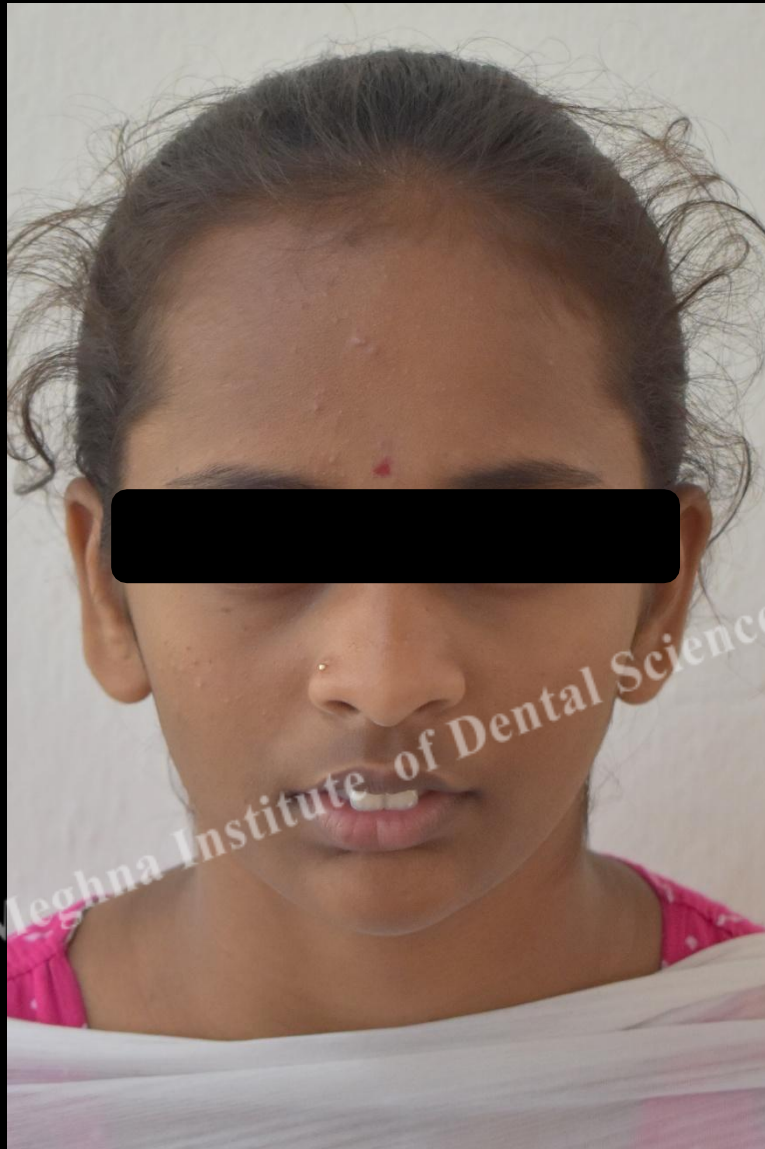

Pre treatment frontal photograph



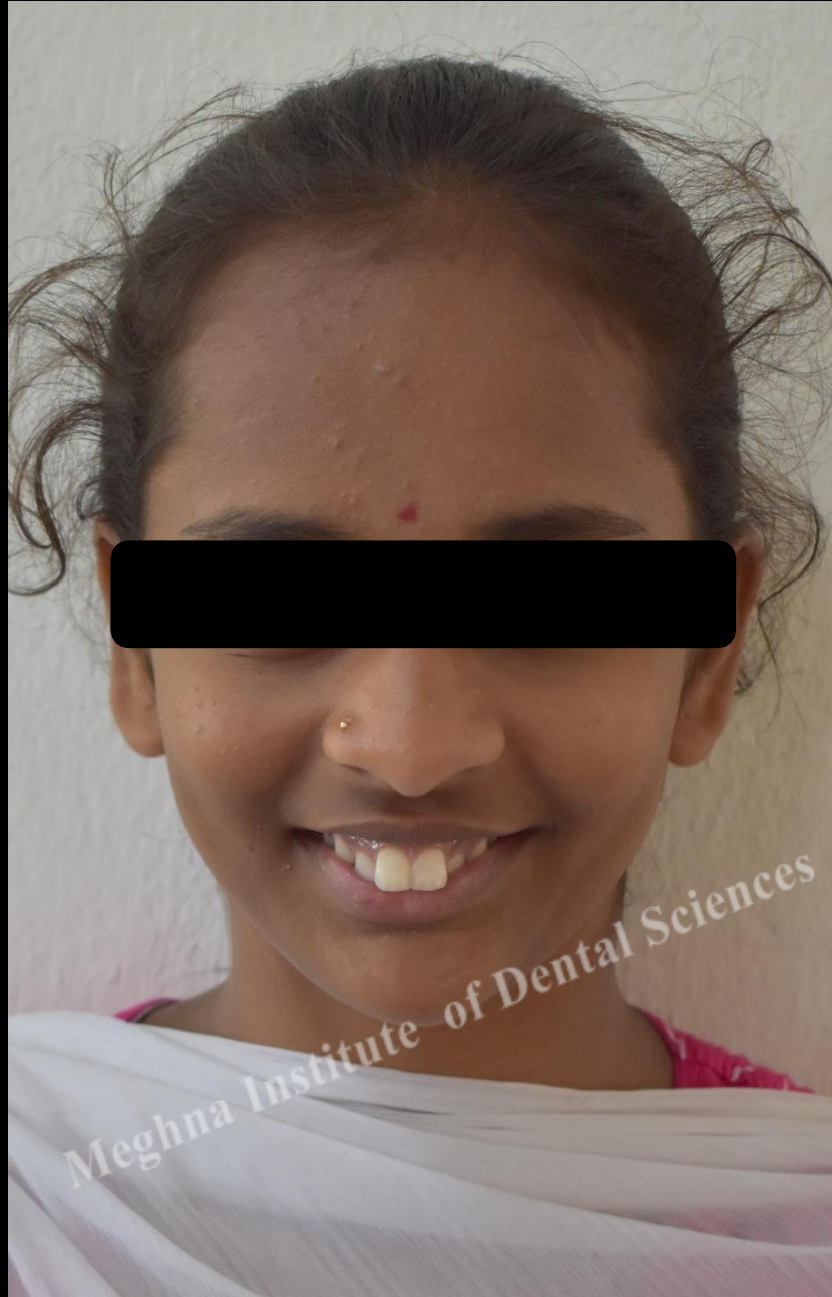

Pre treatment smiling photograph



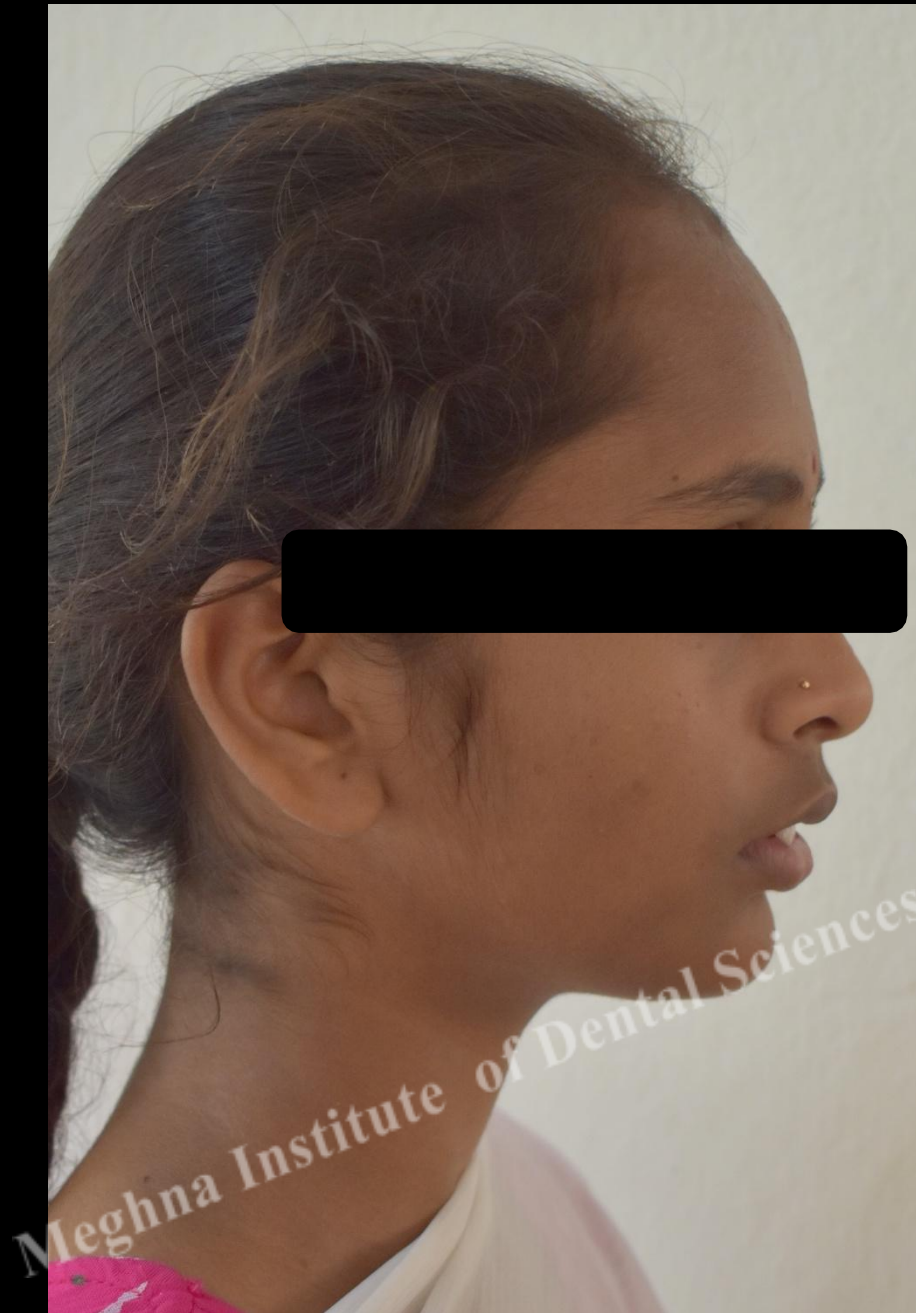

Pre treatment lateral photograph



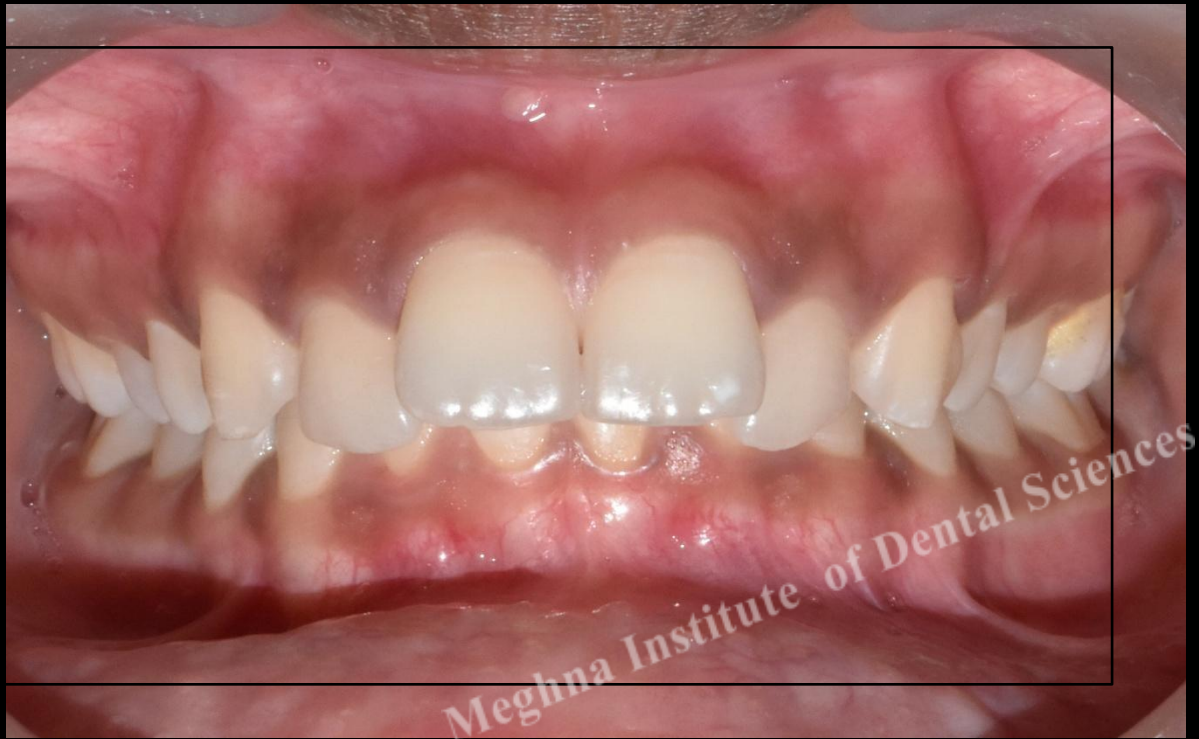

Pre treatment intraoral frontal photograph



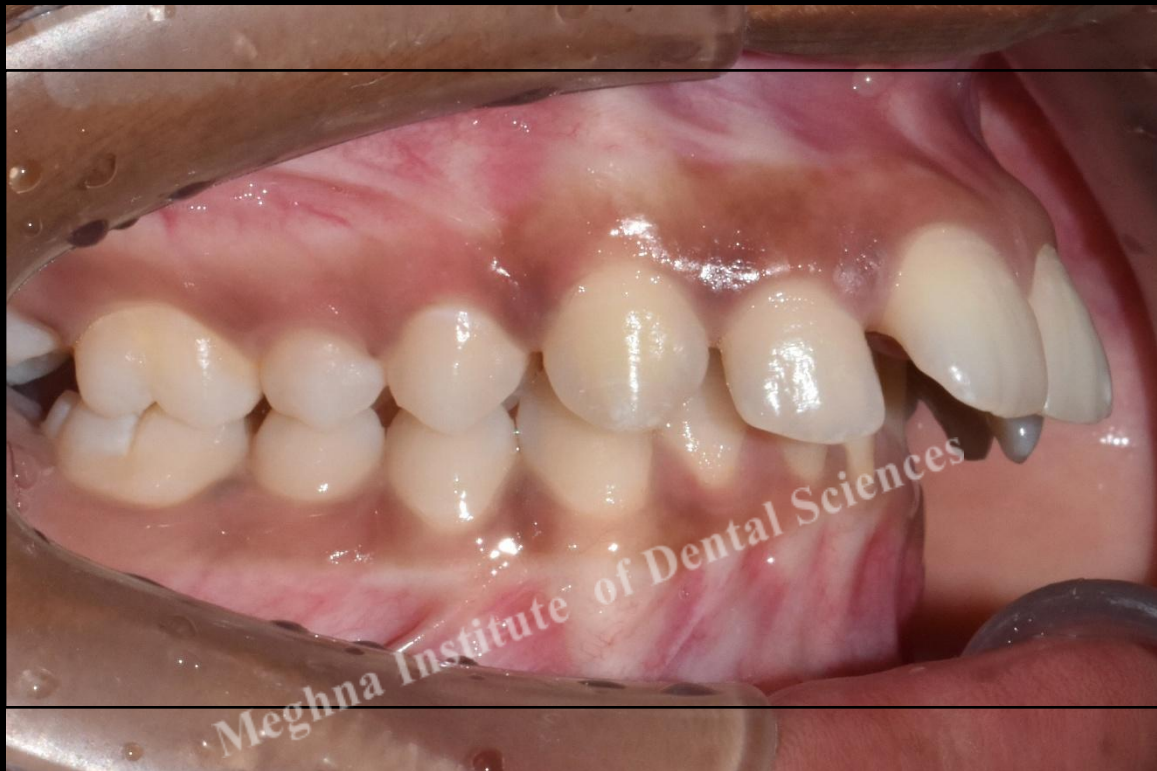

Pre treatment intraoral lateral photograph – Right



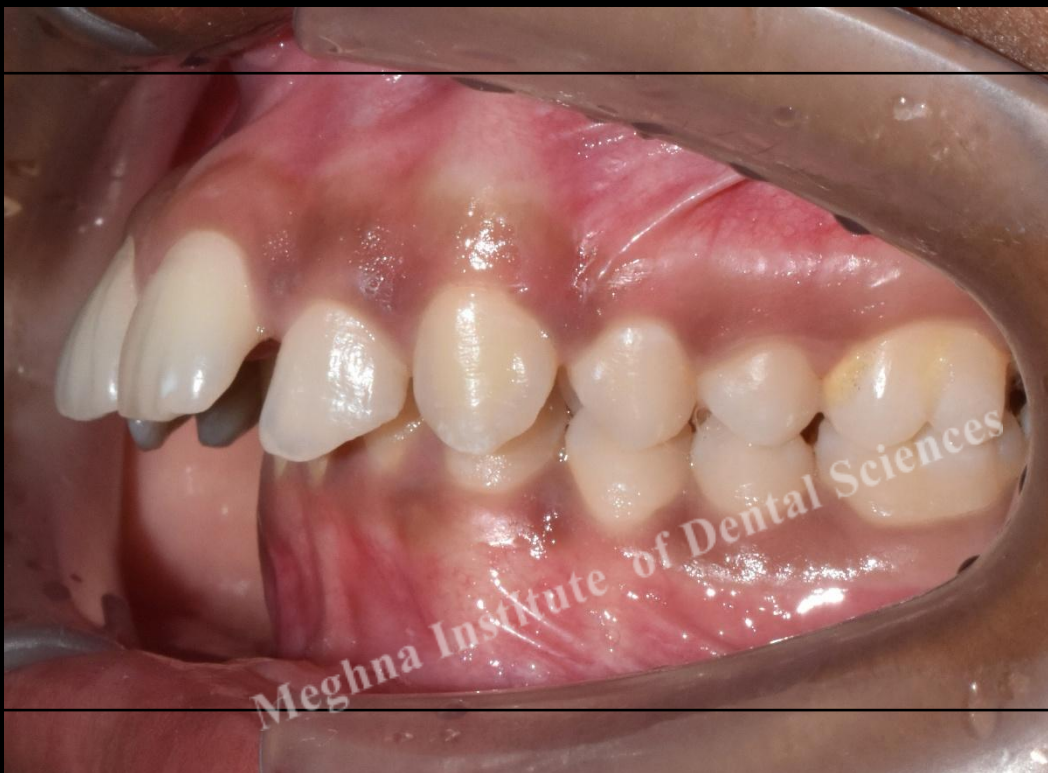

Pre treatment intraoral lateral photograph - Left



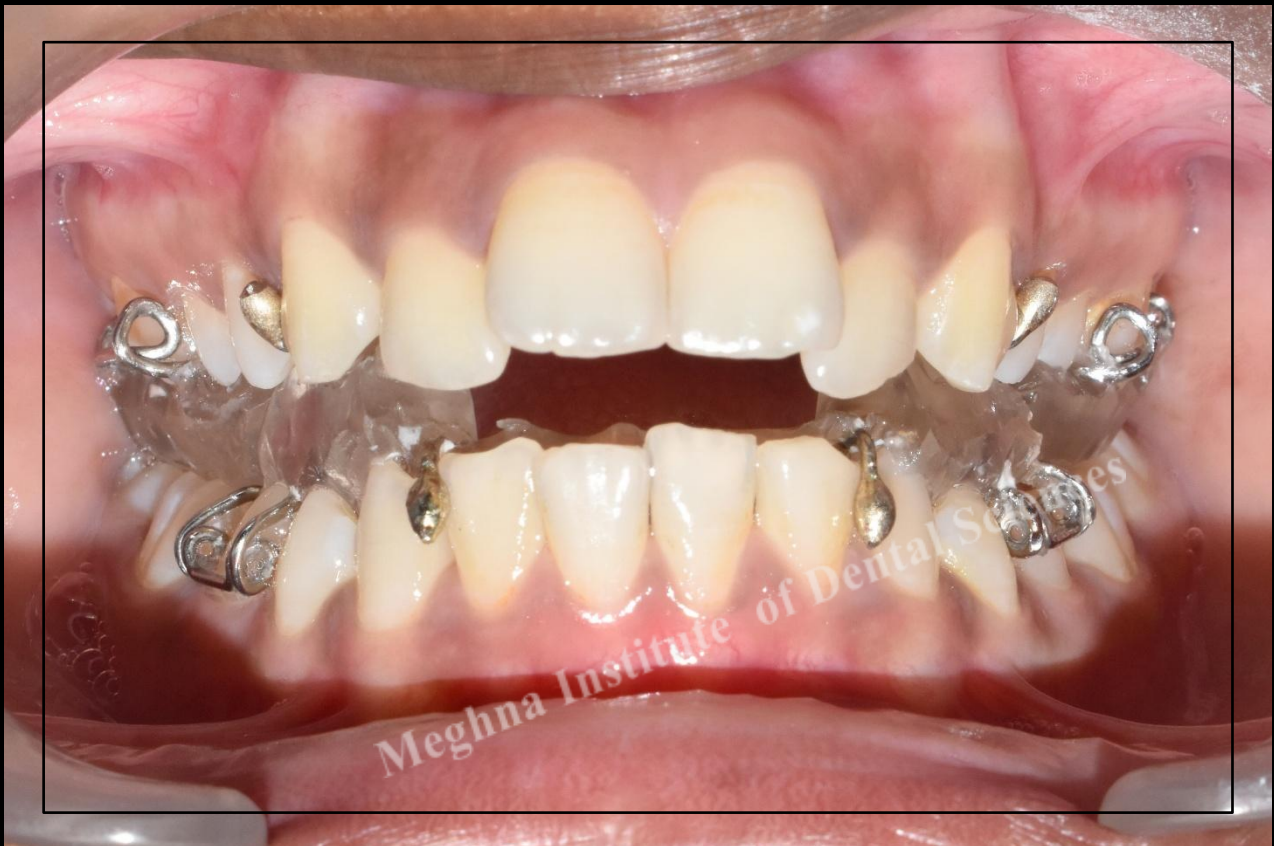

Twin block insertion done by advancing the
mandible by 6mm



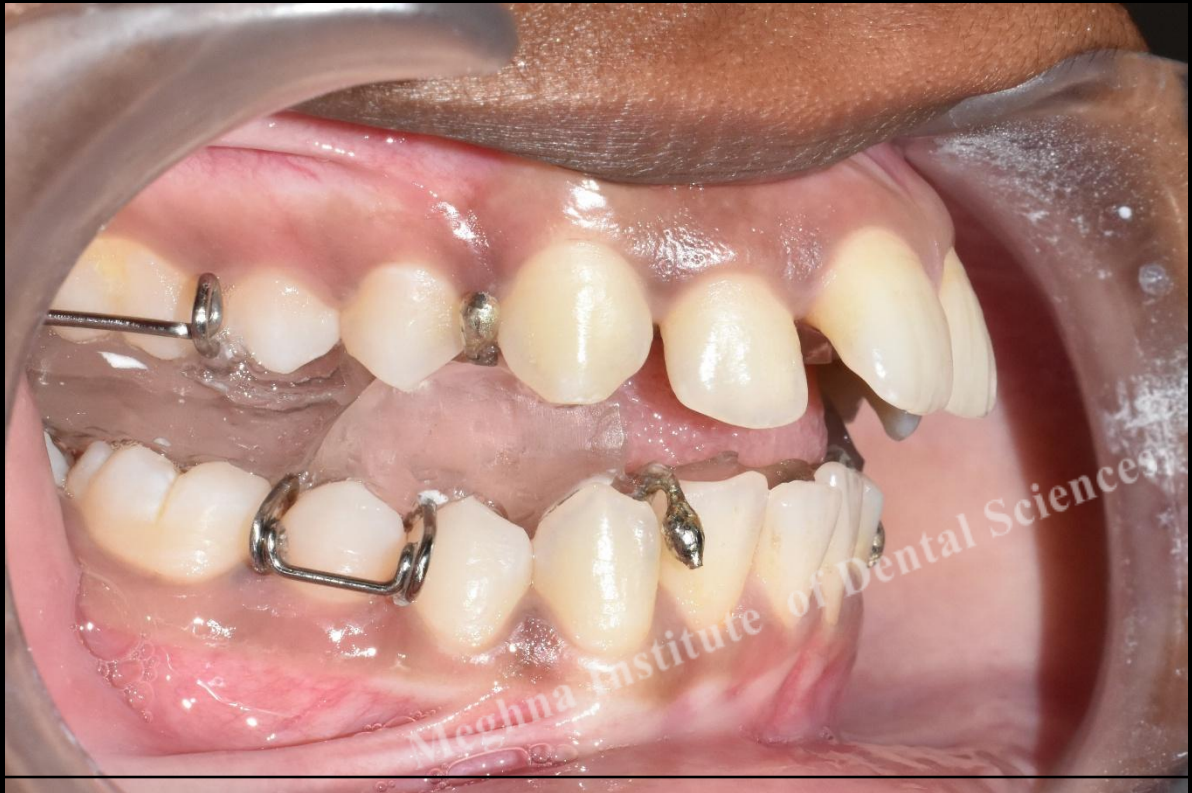

Twin block insertion done by advancing the mandible by 6mm, Lateral photograph – Right



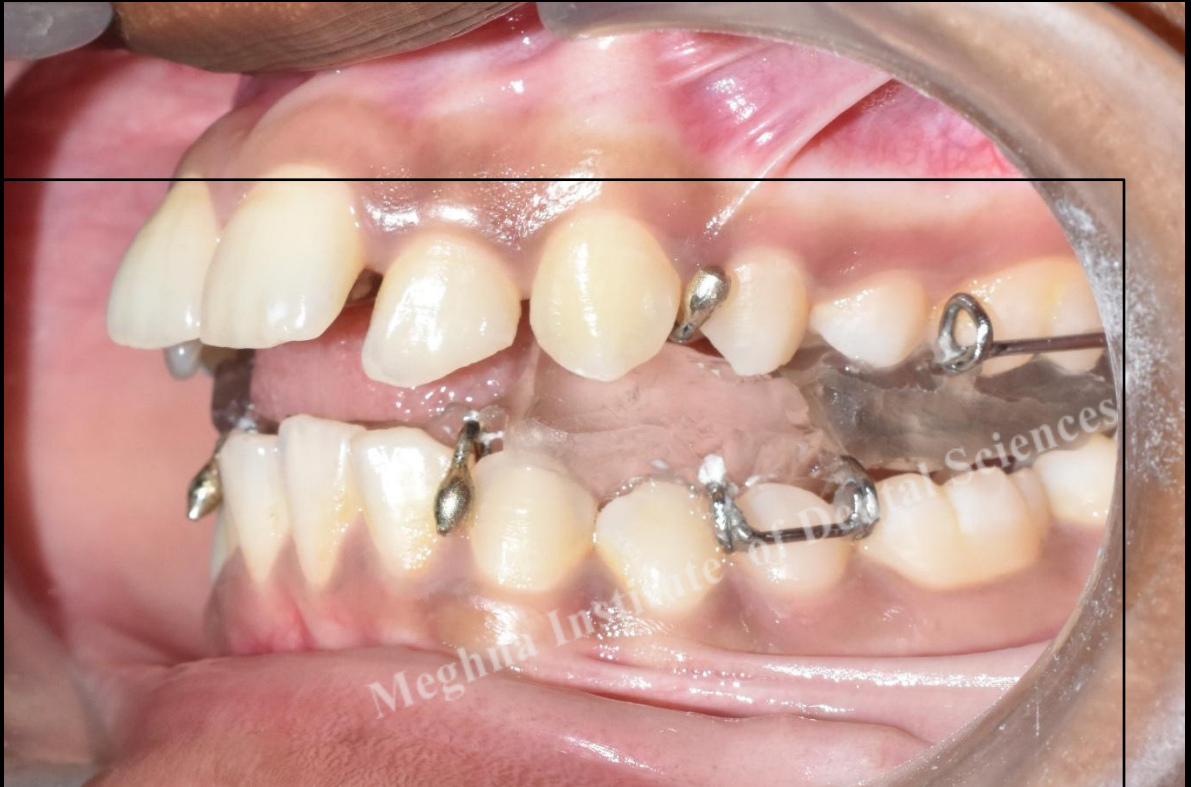

Twin block insertion done by advancing the
mandible by 6mm
Lateral photograph left



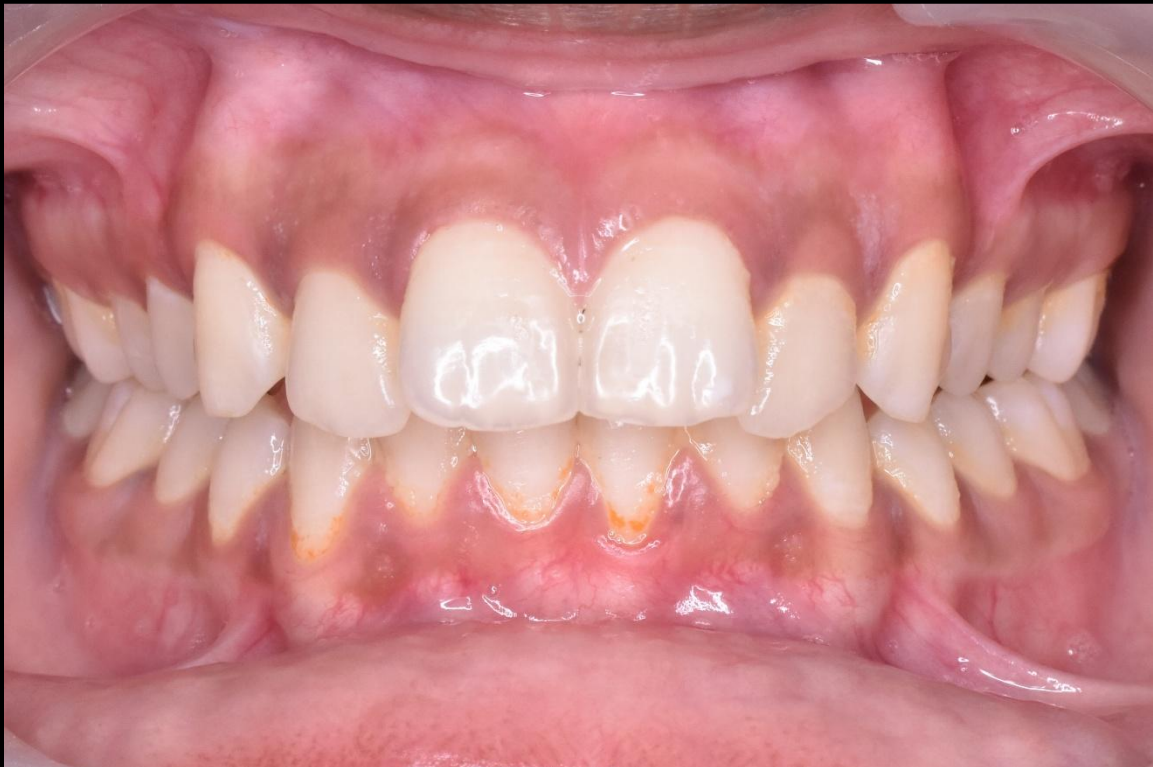

Present stage - intraoral frontal photograph



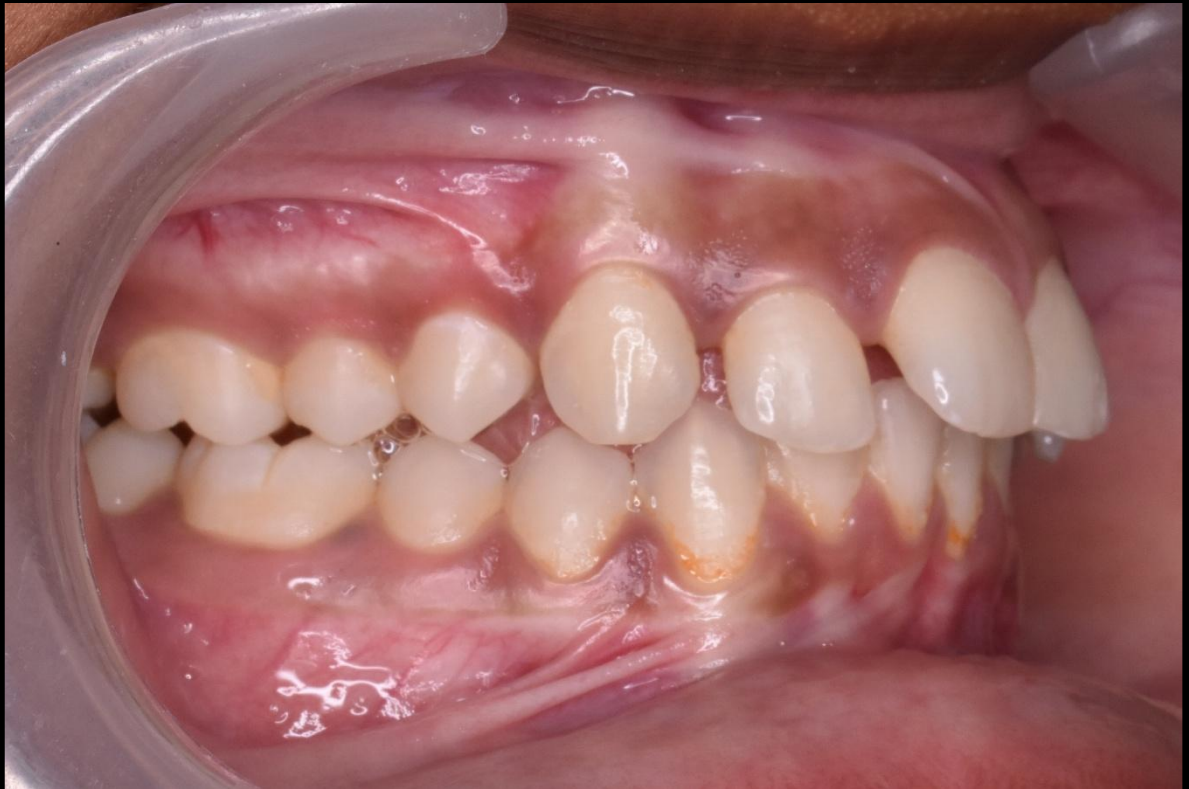

Present stage - intraoral lateral photograph right



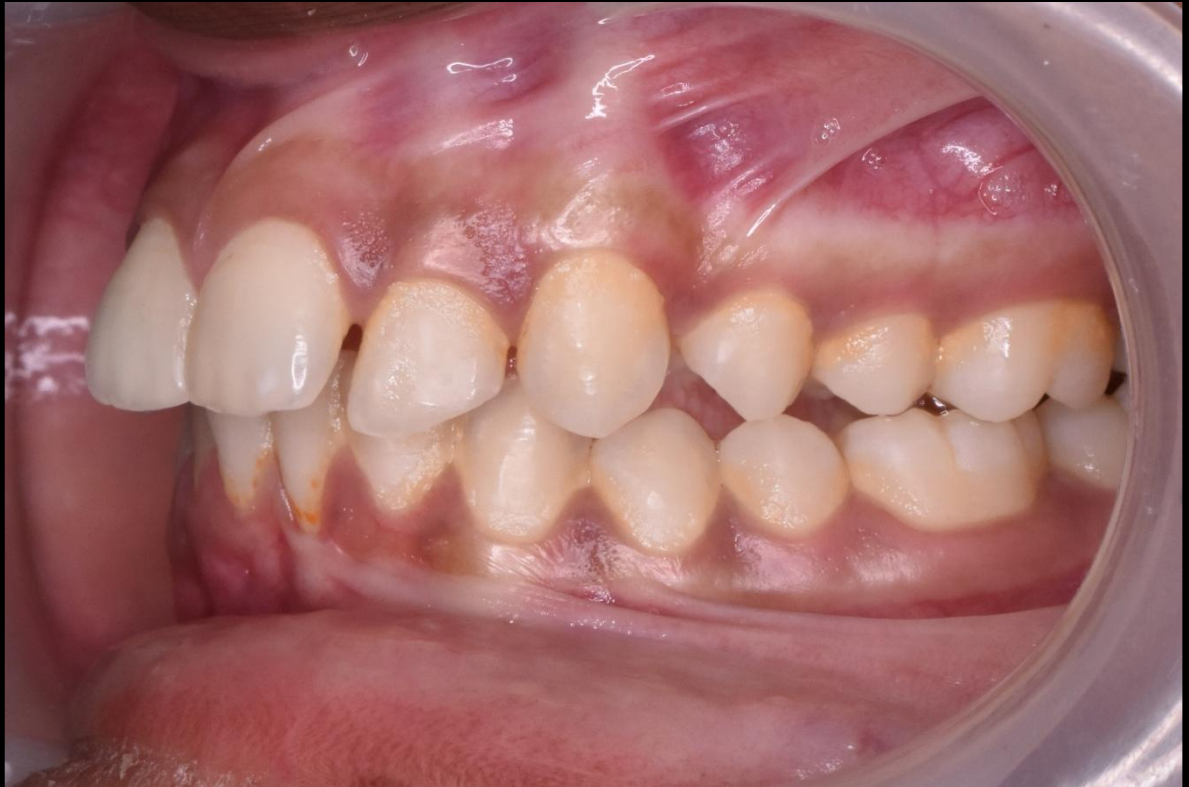

Present stage - intraoral lateral photograph left



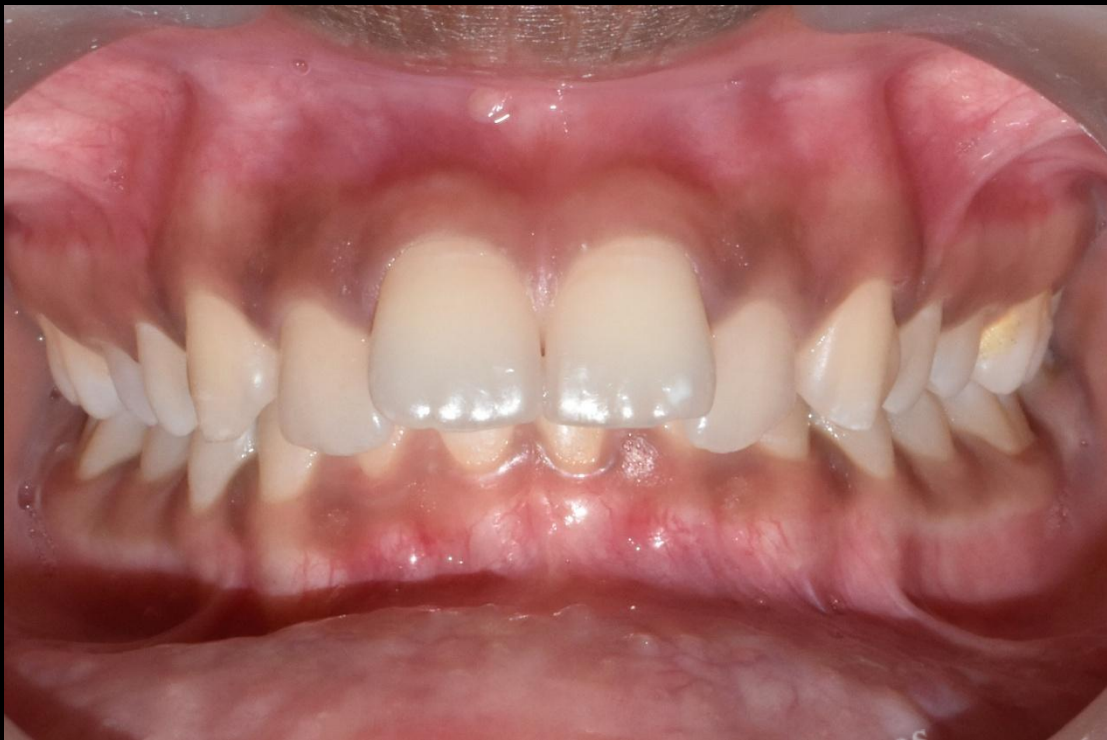

Pre treatment introral frontal photograph



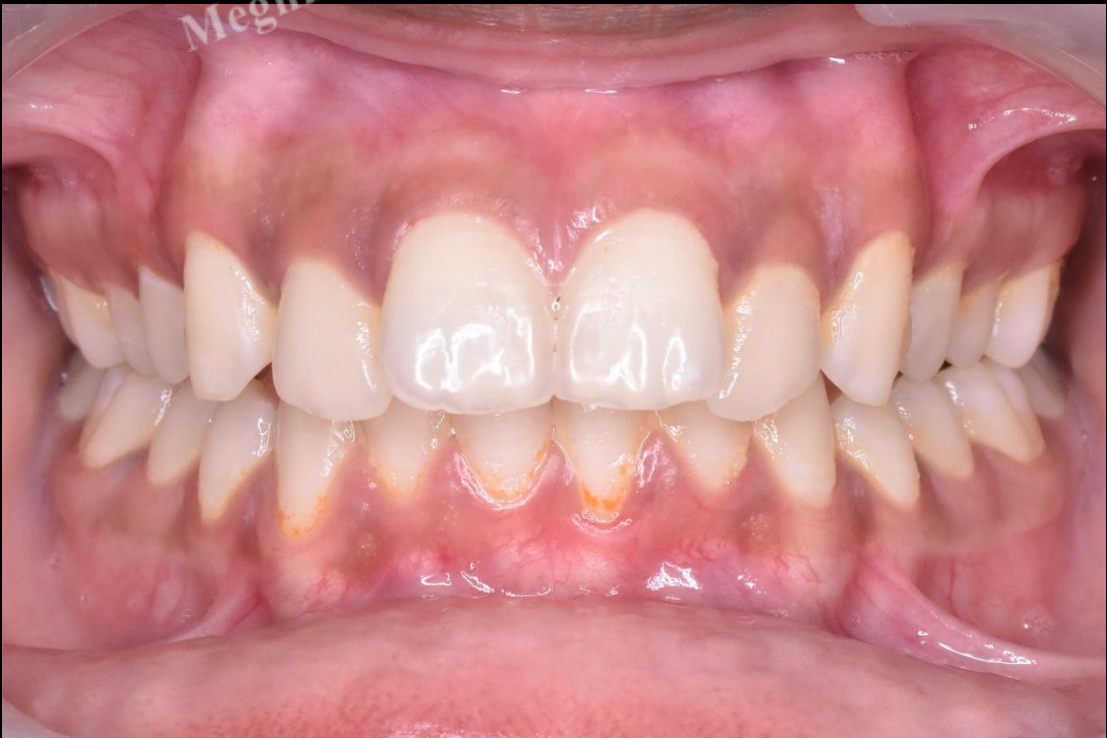

Present stage- intraoral frontal photograph