

Full mouth rehabilitation under general anesthesia



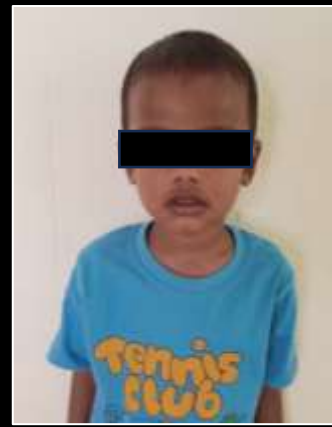

PATIENT NAME Abdul malik

AGE: 4 years

CHIEF COMPLAINT: Pain in the lower right back tooth region since 1 month.

DIAGNOSIS: Severe Early childhood caries

TREATMENT PLAN:

Restorative phase: Advised GIC irt 64,84 and Advised SSC irt 74,54,85

Endodontic therapy: Advised pulpectomy irt 52,61,74,54,85

Surgical phase: Advised Extraction irt 51,62,75

TREATMENT DONE:

GIC restoration irt 64,84, pulpectomy done irt 52,61,74,54 and re-pulpectomy done irt 85 followed by Stainless steel crowns irt 74,54,85 and Extraction done irt 51,62,75 followed by saddle appliance space maintainer irt 75

PRE OP INTRAORAL



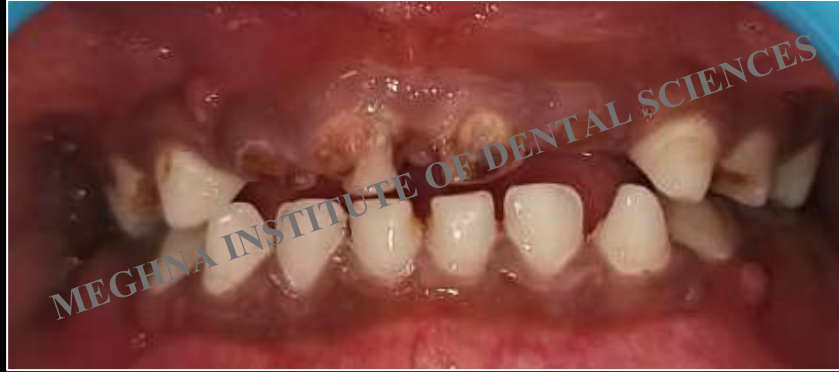

PRE OP FRONTAL VIEW

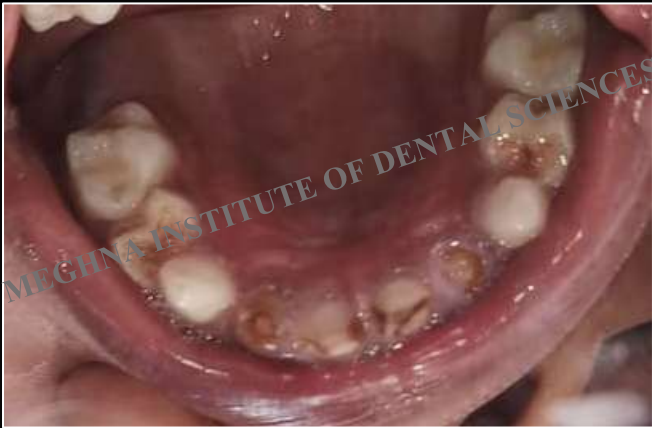

PRE OP MAXILLA OCCLUSAL VIEW

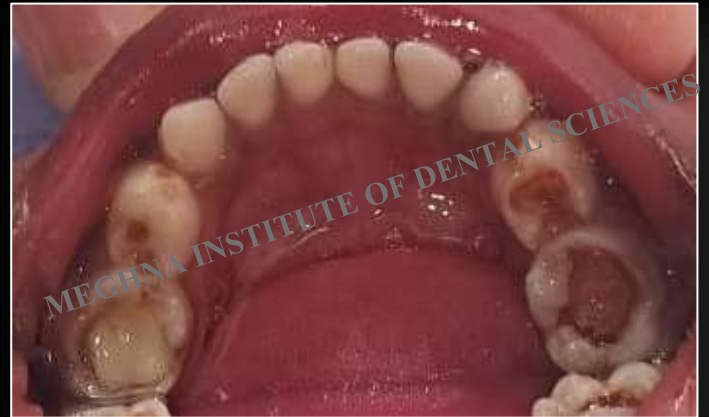

PRE OP MANDIBLE OCCLUSAL VIEW

PRE OP RADIOGRAPHS



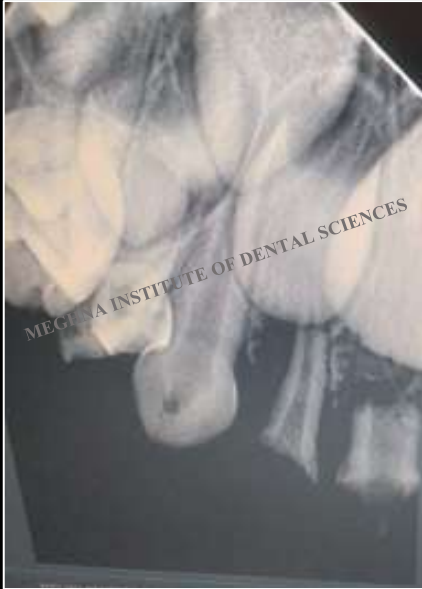

PRE OP RVG IRT 52



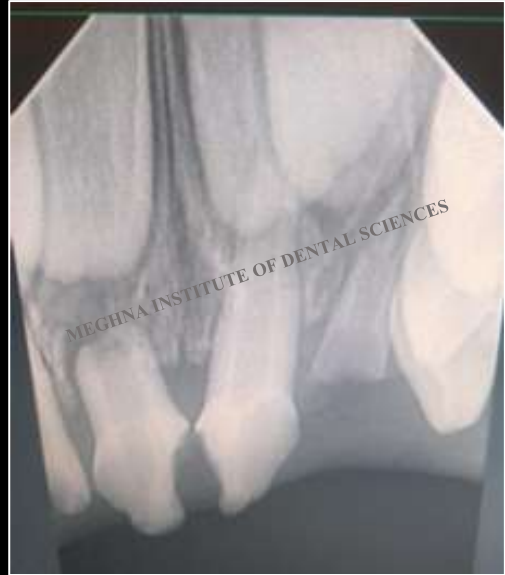

**PRE OP RVG IRT
51,61,62**



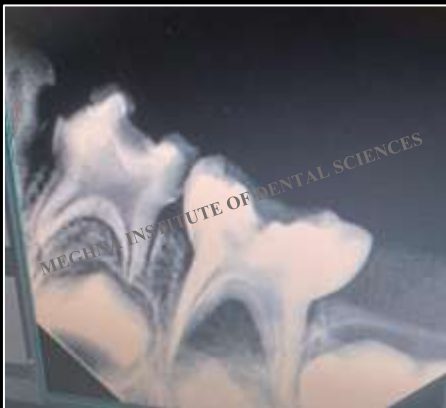

PRE OP RVG IRT 75



PRE OP RVG IRT 85

IN THE OPERATION THEATER



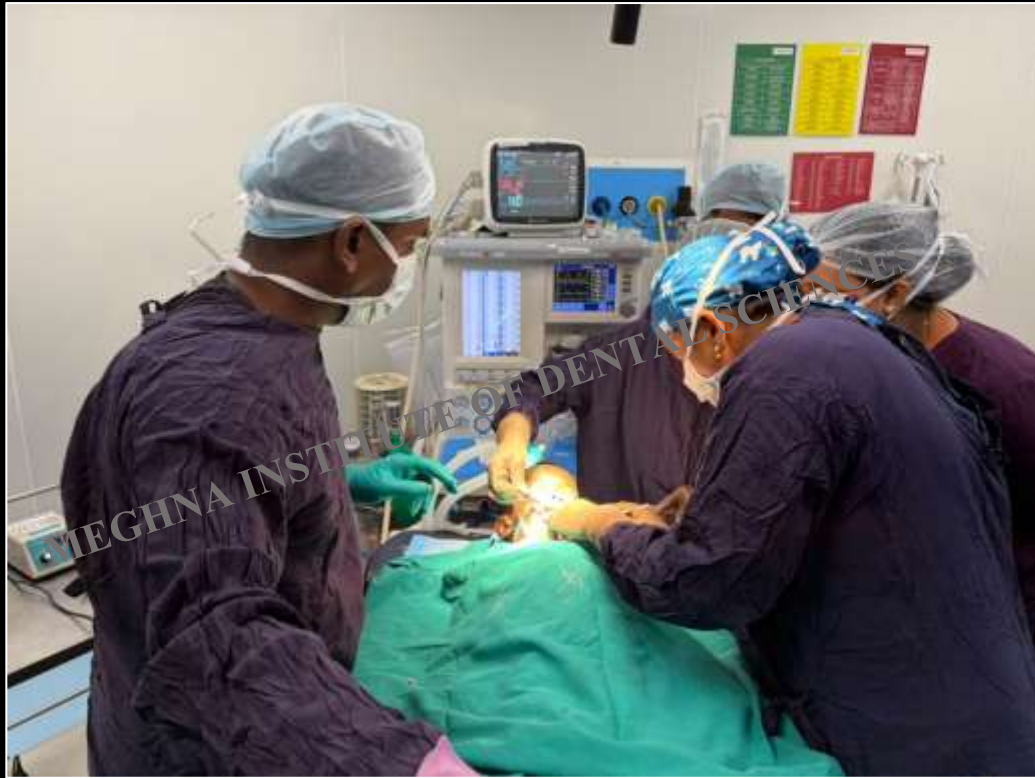

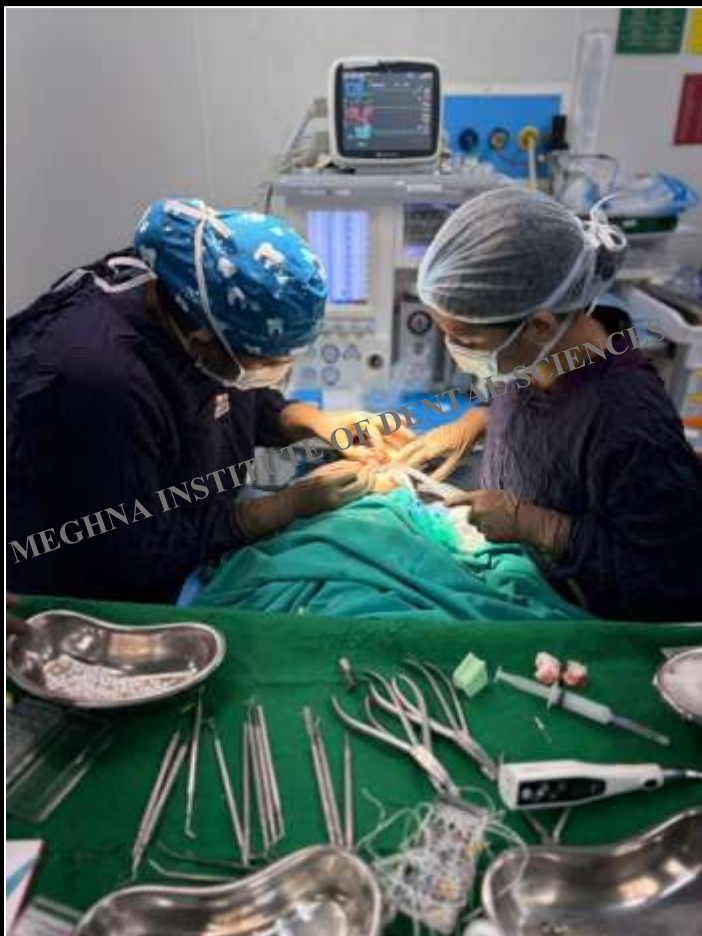

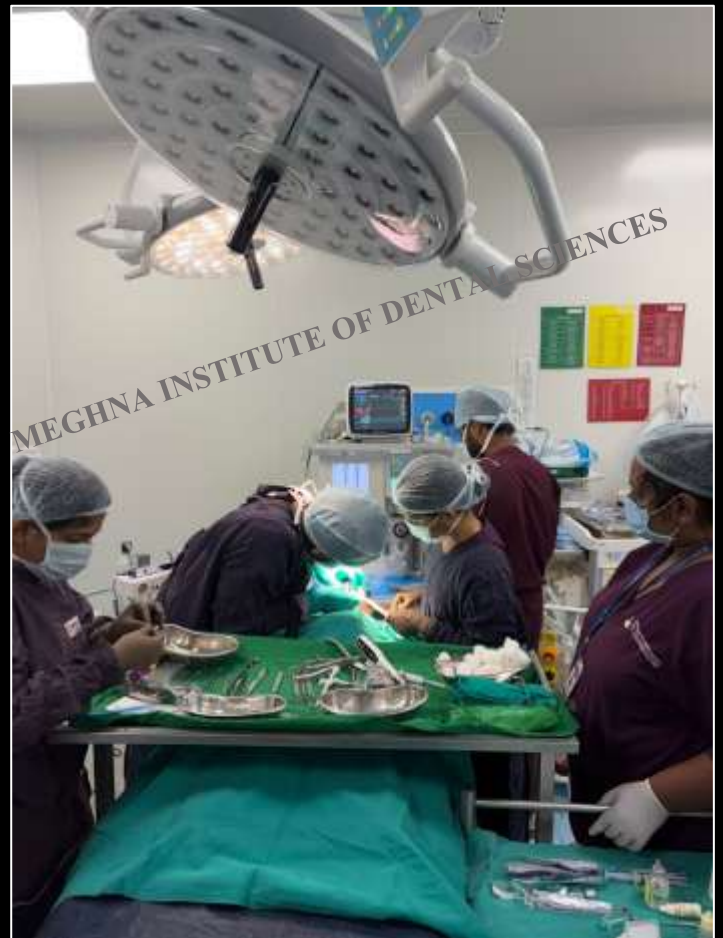

POST OP RADIOGRAPHS



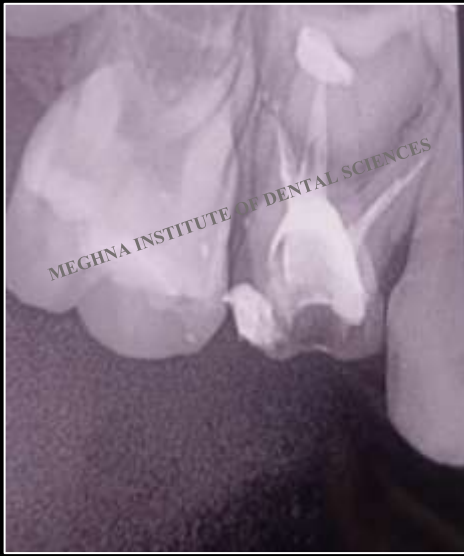

POST OP RVG IRT 54



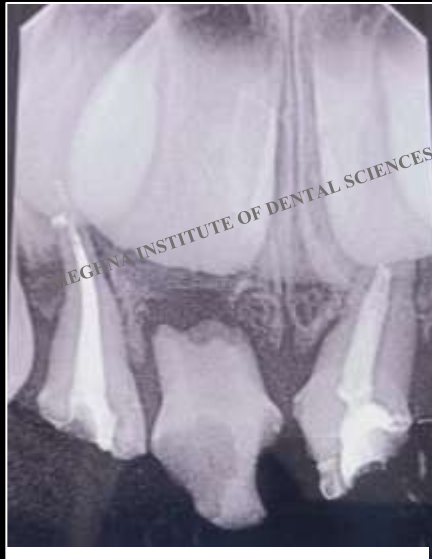

**POST OP RVG IRT
52,61**



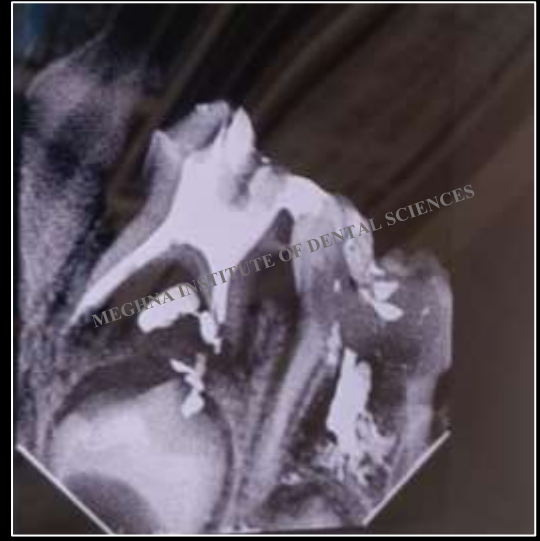

POST OP RVG IRT 74



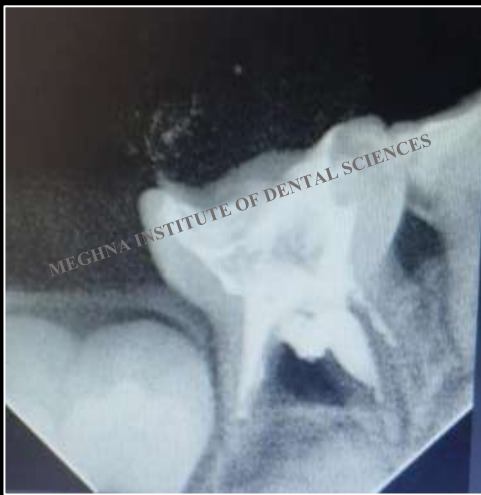

POST OP RVG IRT 85



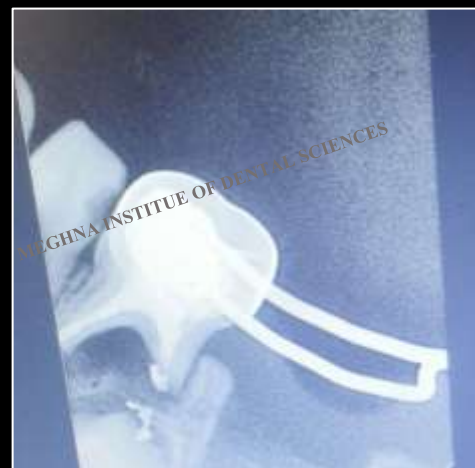

POST OP RVG IRT 75



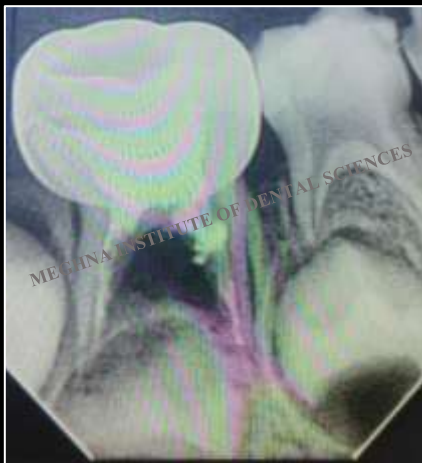

POST OP RVG IRT 85



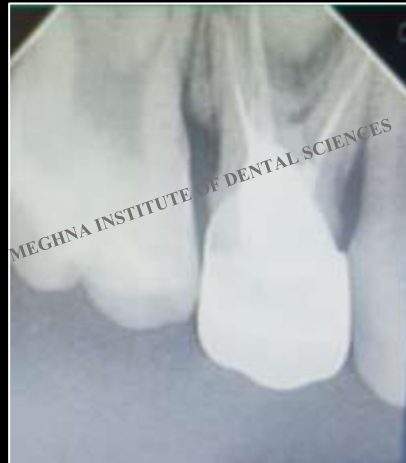

POST OP RVG IRT 54



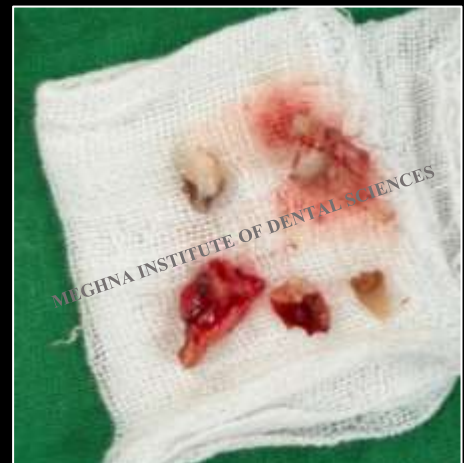

**EXTRACTED TEETH
IRT 51,62,75**

POST OP INTRAORAL



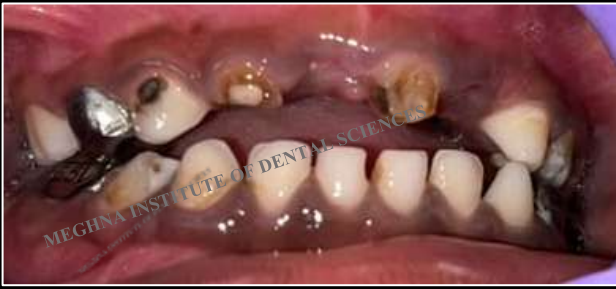

**POST OP RIGHT
LATERAL VIEW**



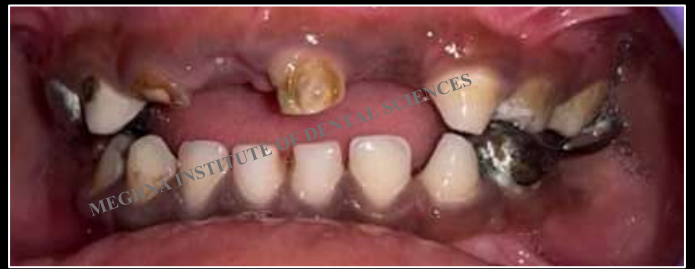

**POST OP LEFT
LATERAL VIEW**



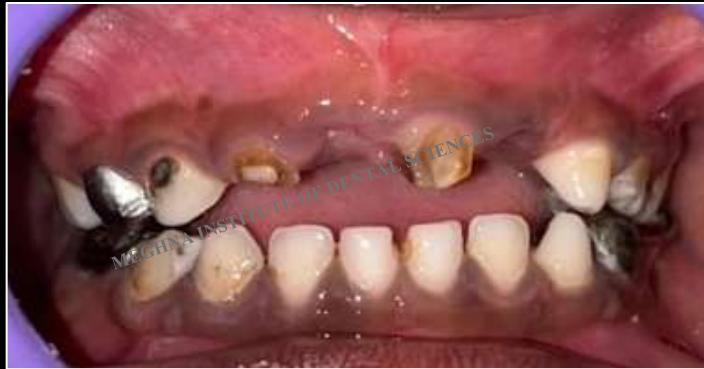

POST OP FRONTAL VIEW



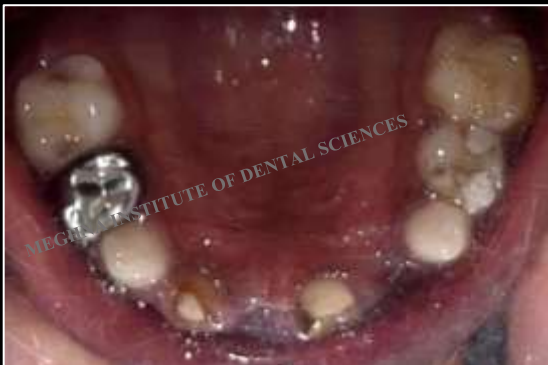

**POST OP MAXILLA
OCCLUSAL VIEW**



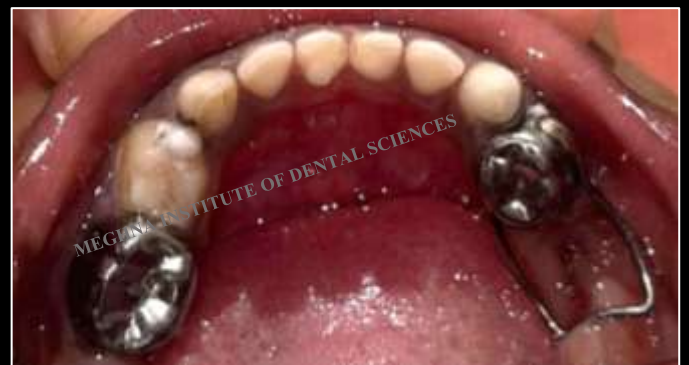

**POST OP MANDIBLE
OCCLUSAL VIEW**