

Anterior crossbite correction with Clear aligner therapy

A 24-year-old adult male patient by name NIKHIL has reported with chief complaint of forwardly placed lower front teeth region . Treatment was planned to correct anterior cross bite and maintain class 1 malocclusion.



Pre treatment frontal photograph



Pre treatment smiling photograph



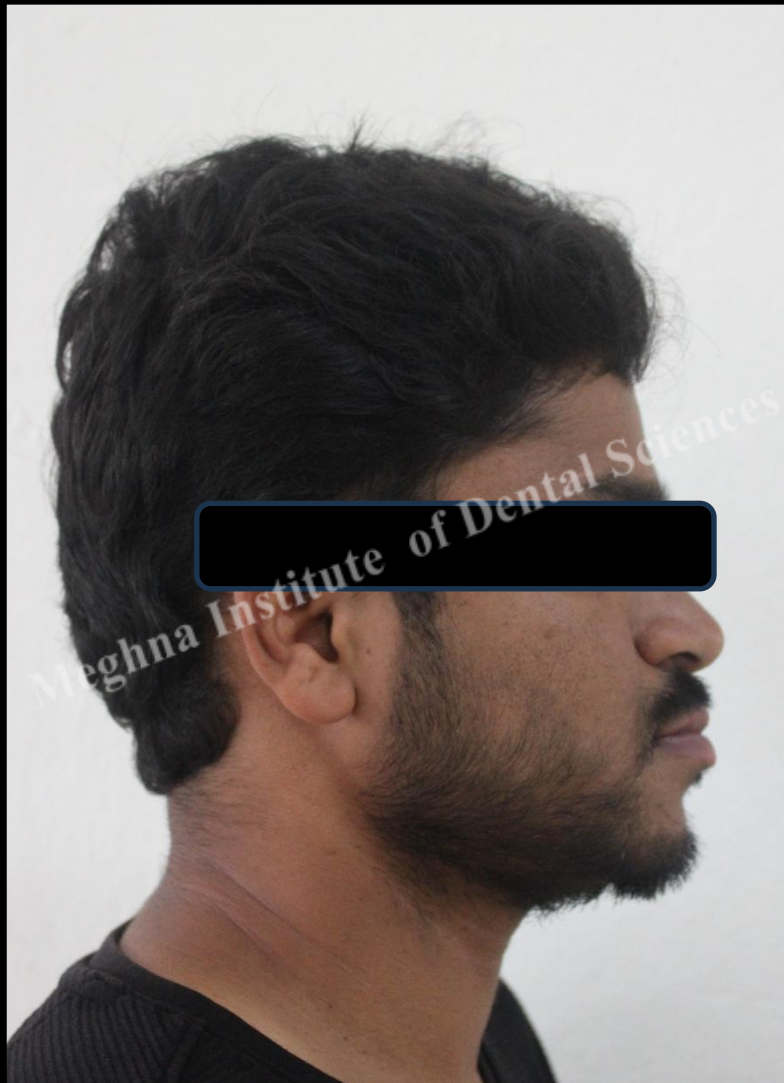

Pre treatment lateral photograph



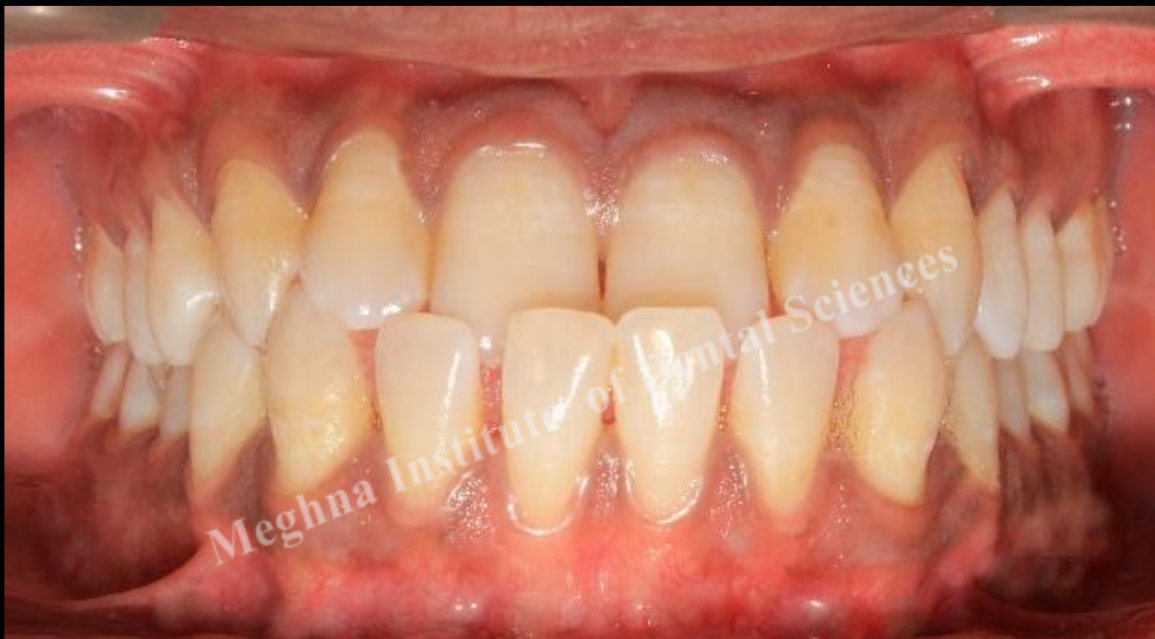

Pre treatment intraoral frontal photograph



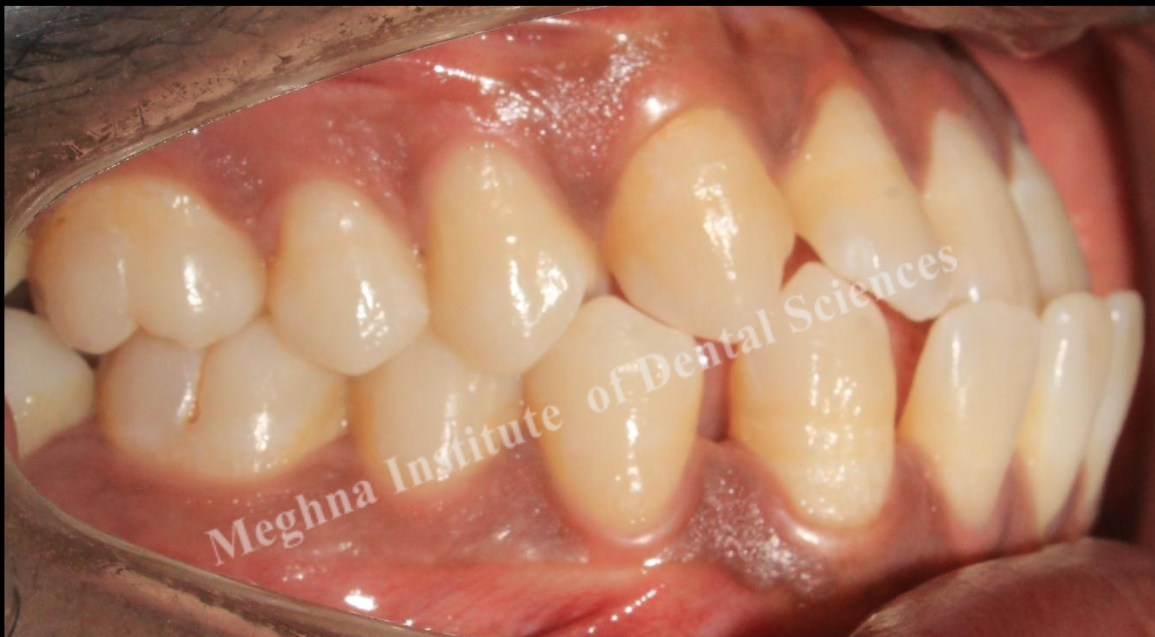

Pre treatment intraoral lateral photograph – Right



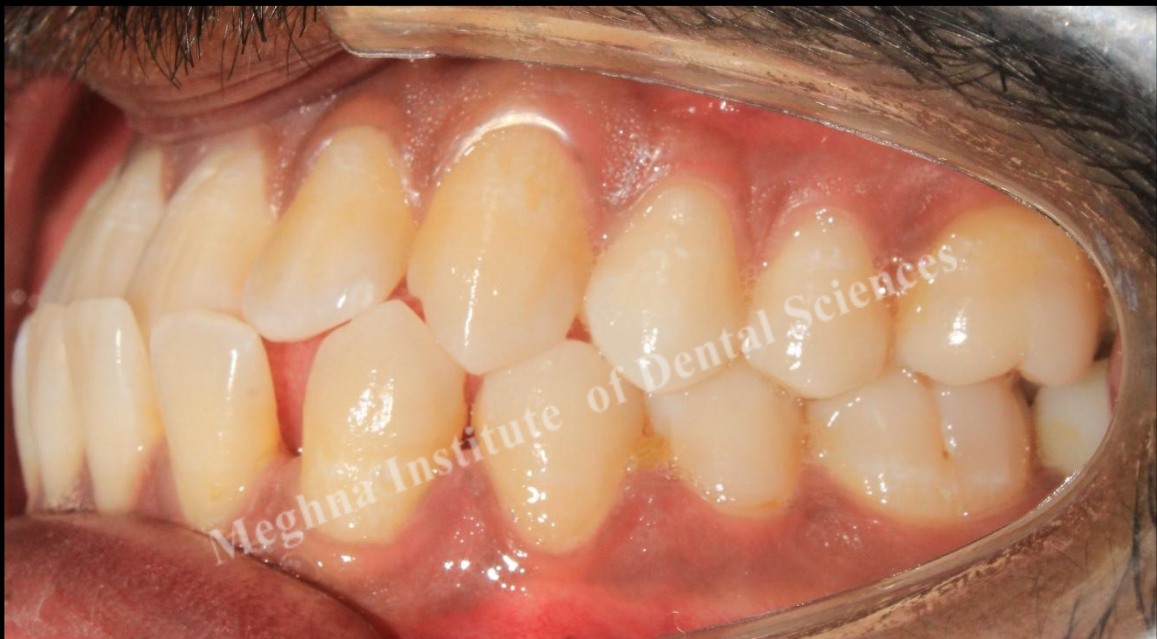

Pre treatment intraoral lateral photograph - Left



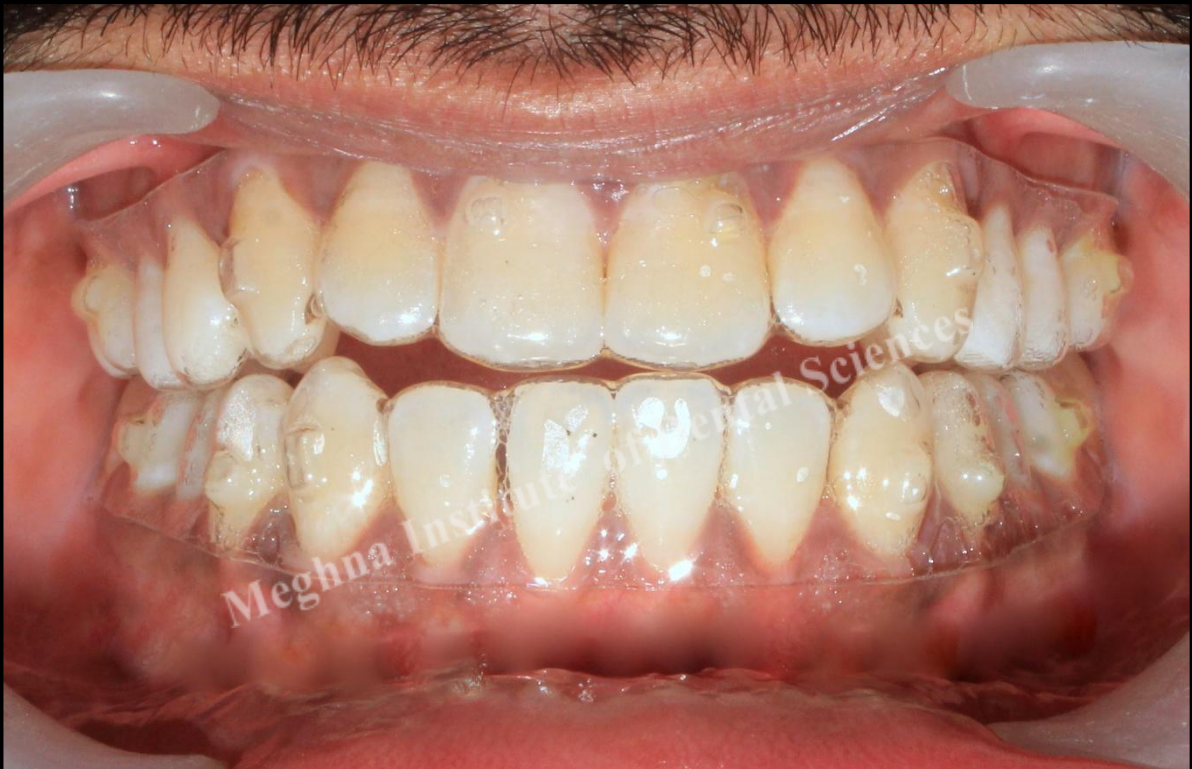

Attachments bonded and 1st aligner tray insertion
frontal photograph



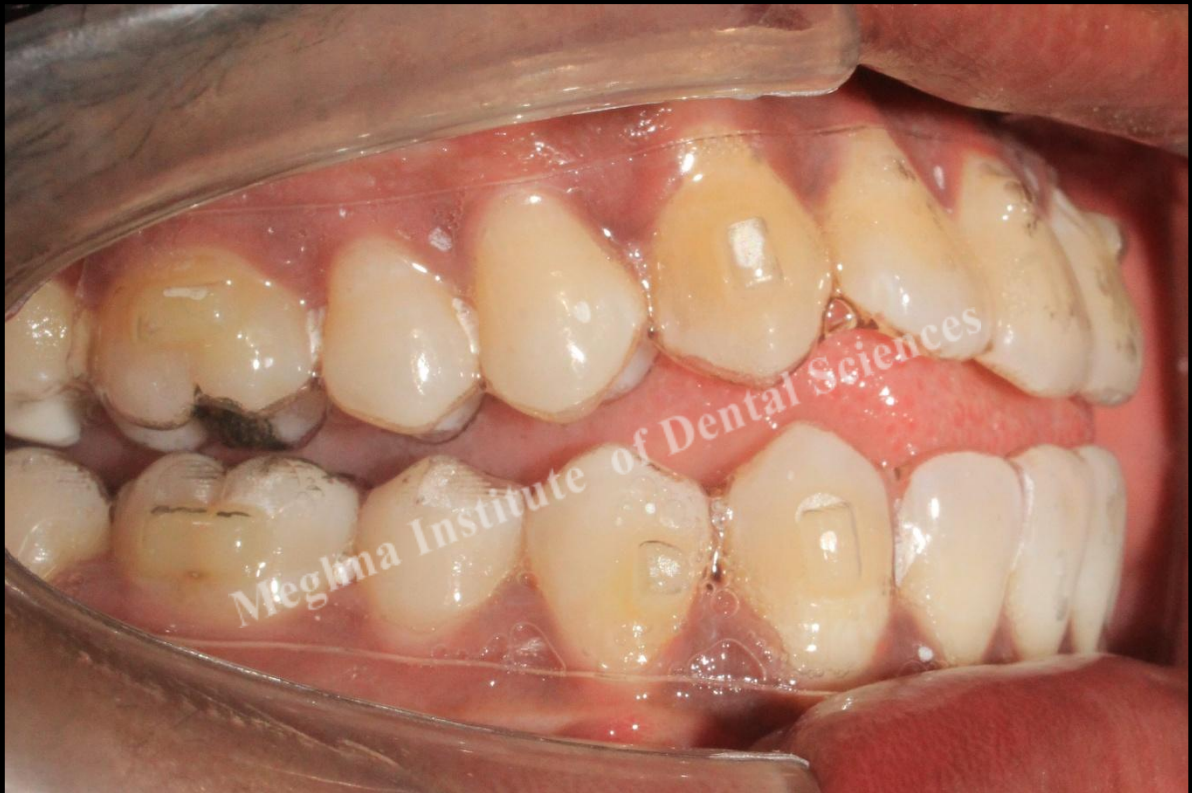

Attachments bonded and 1st aligner tray insertion
Lateral photograph – Right



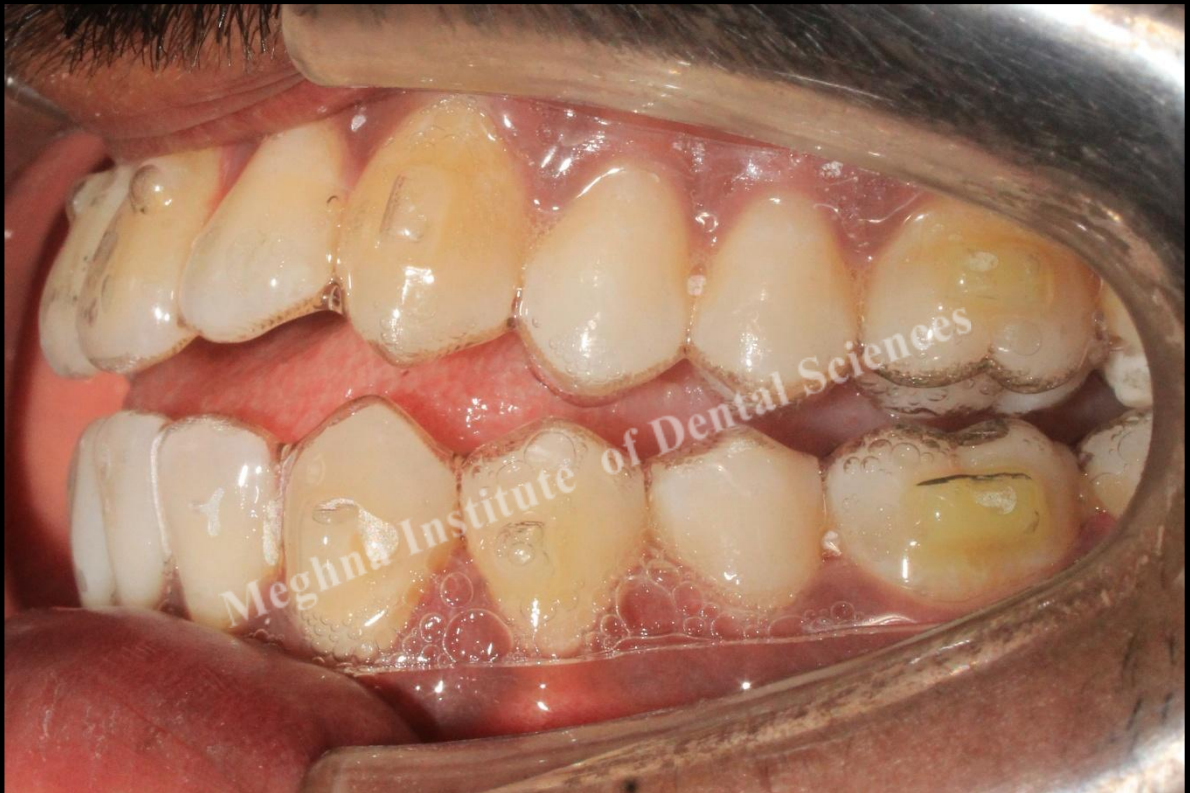

Attachments bonded and 1st aligner tray
insertion Lateral photograph left



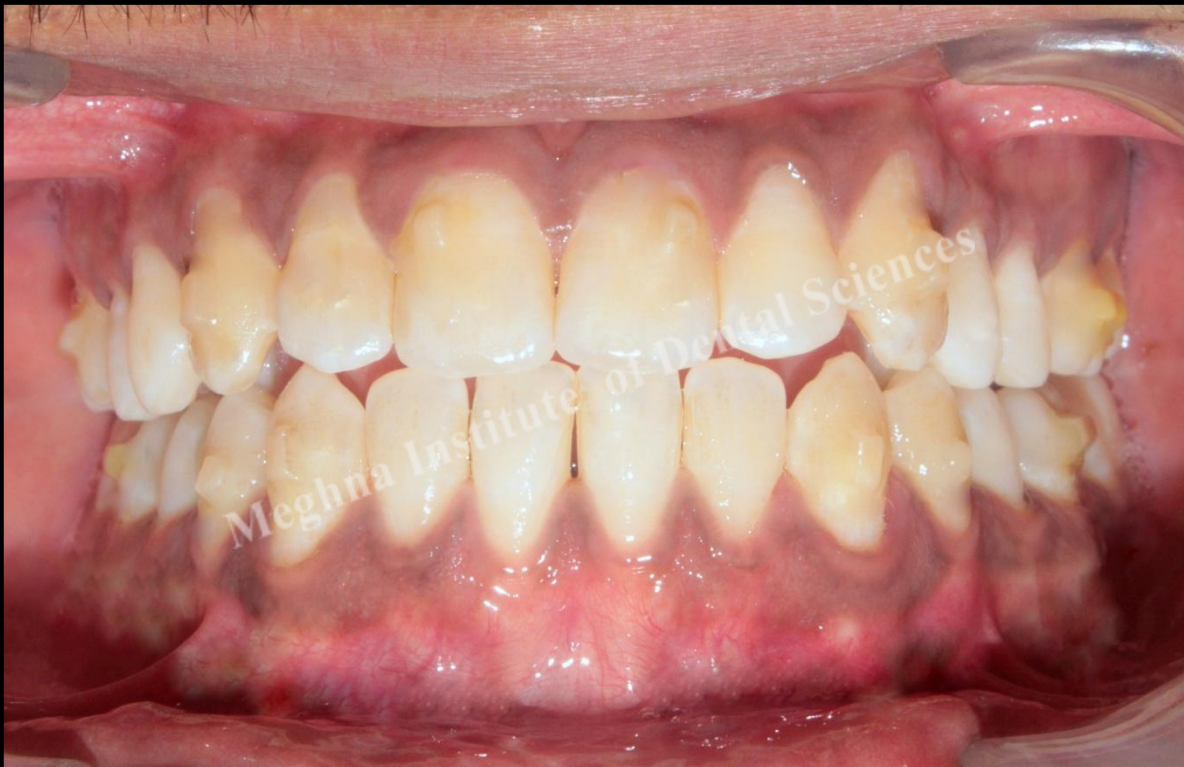

Present stage - intraoral frontal photograph



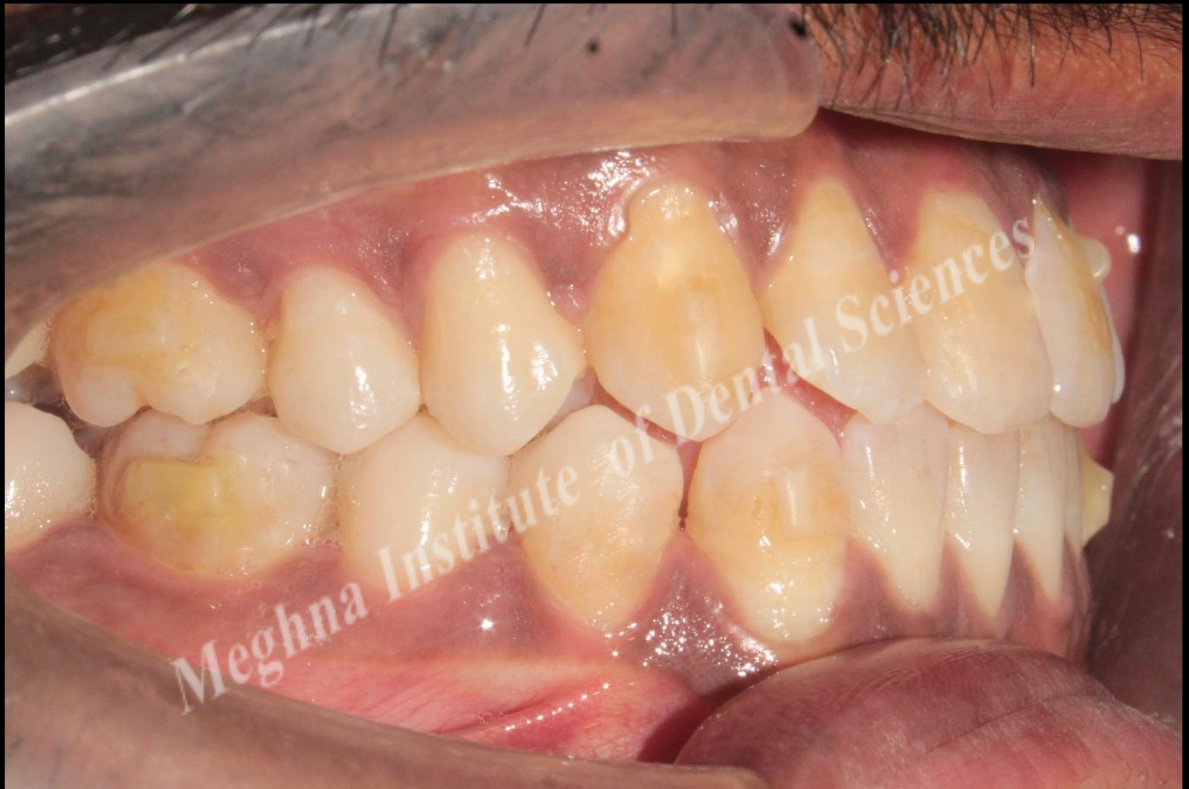

Present stage - intraoral lateral photograph right



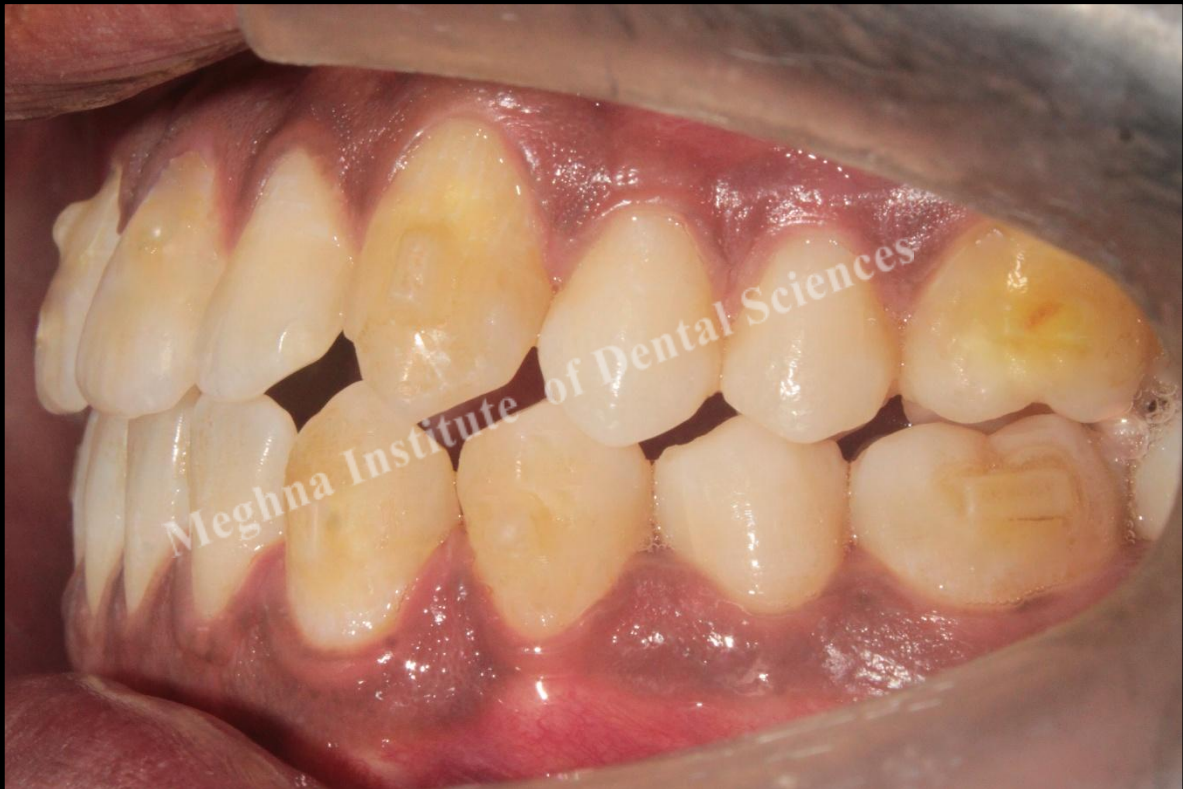

Present stage - intraoral lateral photograph left



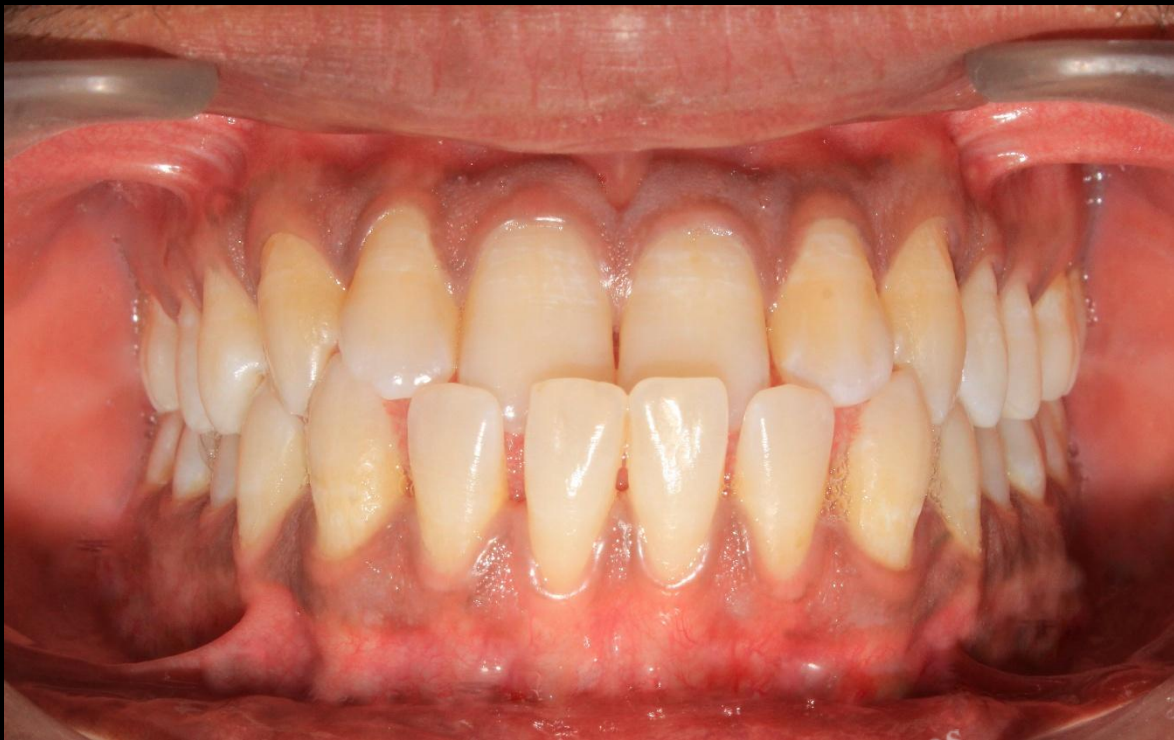

Pre treatment introral frontal photograph



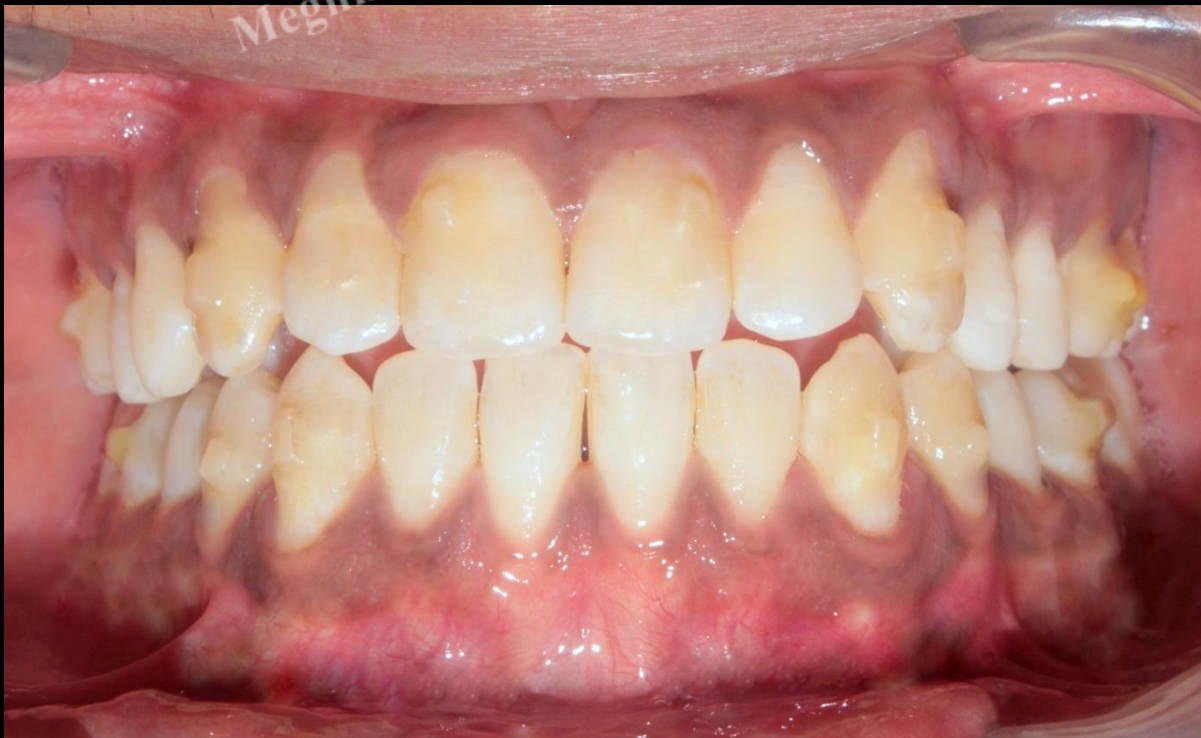

Present stage- intraoral frontal photograph