

A case of Mucocele

A 23 Year old male patient reported to department of ORAL AND MAXILLOFACIAL SURGERY, with a swelling in relation to upper lip region. Patient was suffering with this lesion since 2 weeks, it was pain less, slow growing lesion.



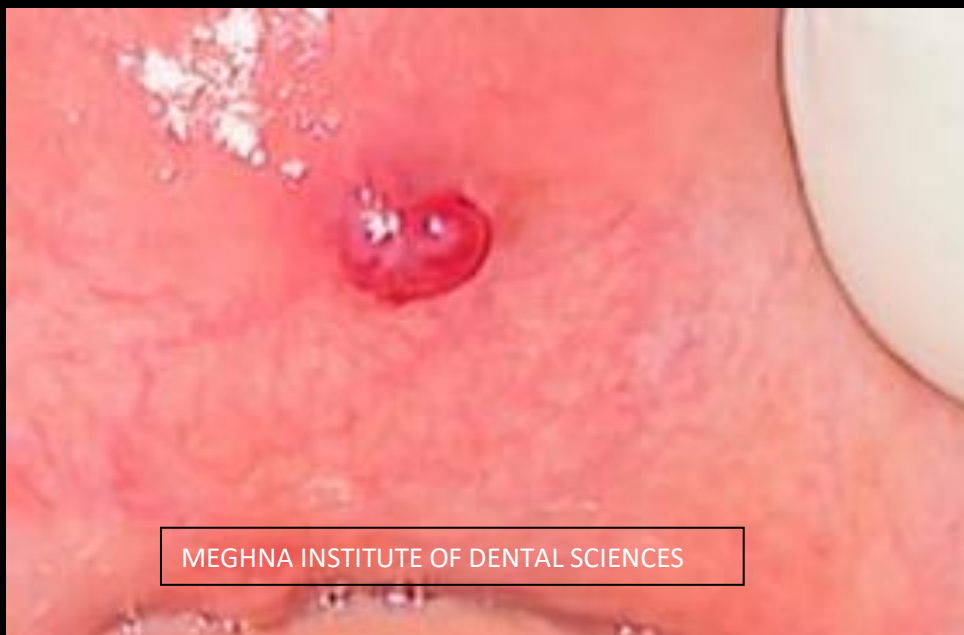

PICTURE OF THE LESION



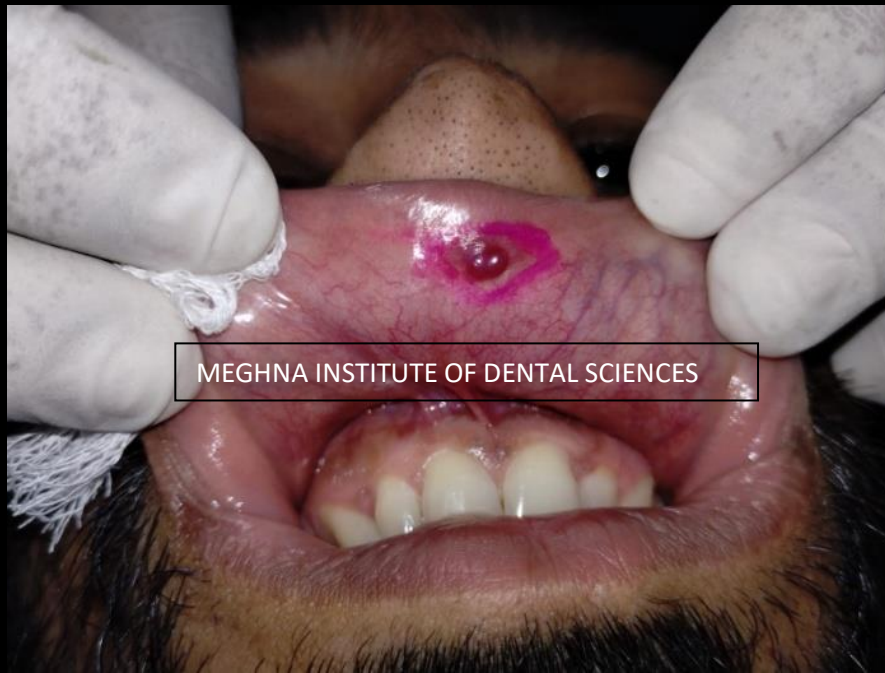

MARKING THE INCISION LINES FOR SURGICAL INTERVENTION



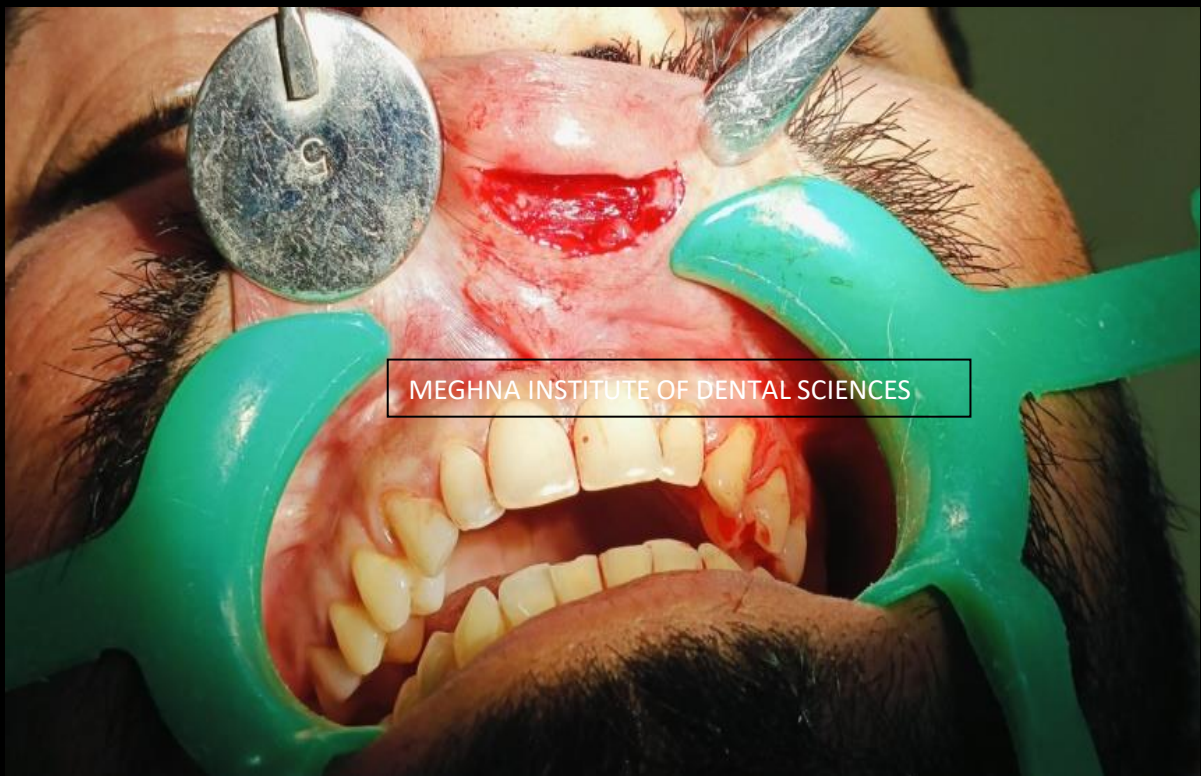

EXCISION OF MUCOCELE



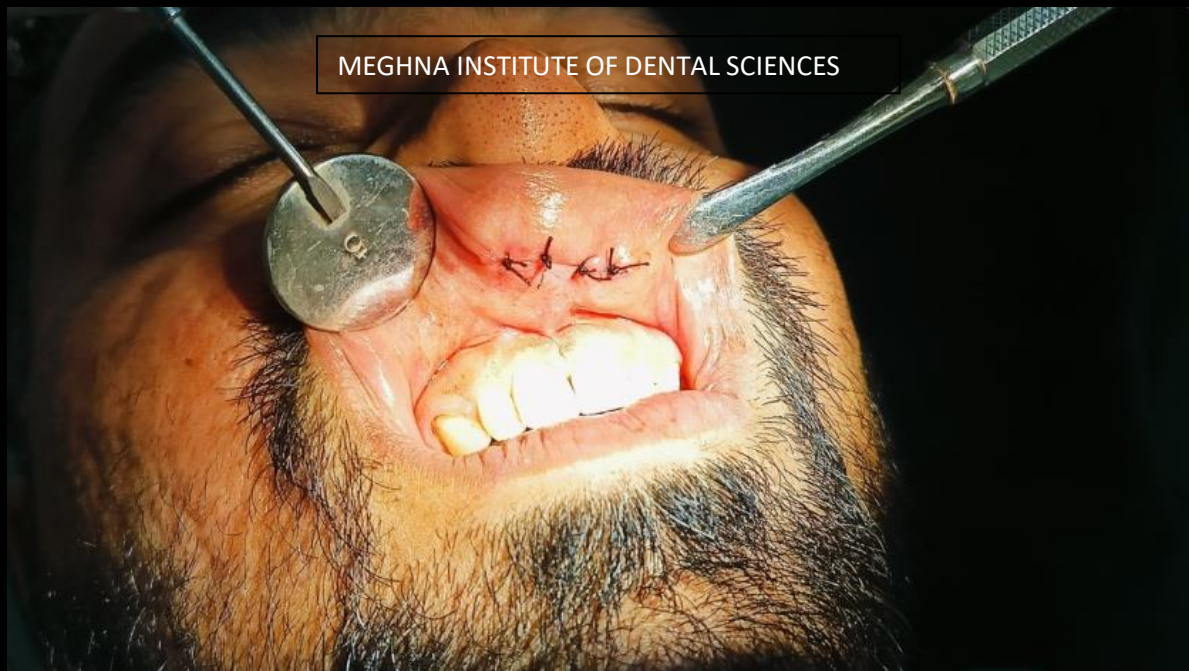

CLOSURE AFTER EXCISION OF THE MUCOCELE